RESEARCH ARTICLE

**OPEN ACCESS** 

ISSN: 1874-3641

## Dexamethasone Intravitreal Implant for Previously Untreated Macular Edema due to Retinal Vein Occlusion: An Open-label Phase IV Study in China



Xun Xu<sup>1,\*</sup>, Kun Liu<sup>1,2</sup>, Weiqi Chen<sup>3</sup>, Youxin Chen<sup>4</sup>, Yan Cui<sup>5</sup>, Mei Han<sup>6</sup>, Wei Liu<sup>7</sup>, Xiang Ma<sup>8</sup>, Jingyu Min<sup>11</sup>, Desiree Owen<sup>12</sup>, Wenbin Wei<sup>9</sup>, Pingfeng Wu<sup>11</sup> and Huizhuo Xu<sup>10</sup>

#### Abstract:

*Introduction/objective:* Effective treatment of retinal vein occlusion (RVO) is critical to improve vision outcomes. Requirements for repeated intravitreal injections highlight the need for treatments with reduced dosing frequency. The open-label, post-approval YANGTZE study (NCT03908307) evaluated dexamethasone implant in Chinese patients with macular edema due to RVO.

Methods: Eligible patients had previously untreated macular edema due to RVO. Patients received dexamethasone implant 700  $\mu$ g and were followed up for 12 months; additional injections were administered based on clinical judgement. Primary endpoints were mean change from baseline (CFB) in best-corrected visual acuity (BCVA), proportion of patients with improvement in BCVA ≥15 letters at month 6, and area under the curve (AUC) of average CFB in BCVA.

**Results:** Overall, 70 patients were enrolled and treated with dexamethasone implant (mean: 2.3 injections). Mean  $\pm$  standard deviation CFB in BCVA was 10.3  $\pm$  12.1 letters at month 6 and 10.5  $\pm$  12.1 letters at month 12 (both p < 0.001 vs. baseline). Improvement from baseline in BCVA of  $\geq$ 15 letters was reported in 34.3% and 37.1% of patients at months 6 and 12, respectively. AUC analysis of CFB in BCVA showed significant improvement (p < 0.001). The most frequent adverse event was increased intraocular pressure, reported in 26 patients (37.1%).

**Discussion:** Despite less frequent administration than typical aVEGF therapy, dexamethasone implant still leads to clinically meaningful improvements in functional and anatomical outcomes.

*Conclusion:* Dexamethasone intravitreal implant was associated with sustained improvements in BCVA in Chinese patients with RVO. Safety outcomes were consistent with previous studies.

Clinical Trial Registration Number: NCT03908307

**Keywords:** Dexamethasone, Intravitreal implant, Macular edema, Retinal vein occlusion, Phase IV study, Untreated patients.

<sup>&</sup>lt;sup>1</sup>Department of Ophthalmology, Shanghai General Hospital, Shanghai 200080, China

<sup>&</sup>lt;sup>2</sup>National Clinical Research Center for Eye Disease, Shanghai 200080, China

<sup>&</sup>lt;sup>3</sup>Department of Ophthalmology, Joint Shantou International Eye Center of Shantou University and The Chinese University of Hongkong, Shantou, Guangdong 515041, China

<sup>&</sup>lt;sup>4</sup>Department of Ophthalmology, Peking Union Medical College Hospital, Beijing 100730, China

 $<sup>^{5}</sup>$ Department of Ophthalmology, Qilu Hospital of Shandong University, Jinan, Shandong 250012, China

<sup>&</sup>lt;sup>6</sup>Department of Ophthalmology, Tianjin Eye Hospital, Tianjin 300020, China

<sup>&</sup>lt;sup>7</sup>Eye & ENT Hospital of Fudan University, Shanghai 200031, China

<sup>&</sup>lt;sup>8</sup>The First Affiliated Hospital of Dalian Medical University, Liaoning 116011, China

<sup>&</sup>lt;sup>9</sup>Beijing Tong Ren Hospital, CMI, Beijing 100730, China

<sup>&</sup>lt;sup>10</sup>Department of Ophthalmology, Xiangya Hospital of Central South University, Hunan 410008, China

<sup>&</sup>lt;sup>11</sup>AbbVie China, Shanghai 200041, China

<sup>&</sup>lt;sup>12</sup>AbbVie, Mettawa, Illinois, USA

© 2025 The Author(s). Published by Bentham Open.

This is an open access article distributed under the terms of the Creative Commons Attribution 4.0 International Public License (CC-BY 4.0), a copy of which is available at: https://creativecommons.org/licenses/by/4.0/legalcode. This license permits unrestricted use, distribution, and reproduction in any medium, provided the original author and source are credited.

\*Address correspondence to this author at the Department of Ophthalmology, Shanghai General Hospital, Shanghai 200080, China; E-mail: drxuxun@tom.com

Cite as: Xu X, Liu K, Chen W, Chen Y, Cui Y, Han M, Liu W, Ma X, Min J, Owen D, Wei W, Wu P, Xu H. Dexamethasone Intravitreal Implant for Previously Untreated Macular Edema due to Retinal Vein Occlusion: An Open-label Phase IV Study in China. Open Ophthalmol J, 2025; 19: e18743641351234. http://dx.doi.org/10.2174/0118743641351234250611102601



Received: September 20, 2024 Revised: February 13, 2025 Accepted: February 26, 2025 Published: June 13, 2025



Send Orders for Reprints to reprints@benthamscience.net

#### 1. INTRODUCTION

Macular edema is defined as swelling in the macular area and is often associated with blurry vision [1, 2]. Various causes have been identified, including diabetic retinopathy, age-related macular degeneration, retinitis pigmentosa, uveitis, retinal vein occlusion (RVO), eye surgery, and certain medications [1, 2]. RVO is the second most common retinal vascular disease and an important cause of vision loss in older patients. It can be divided into two types based on the location of the occluded vein [3]. Central retinal vein occlusion (CRVO) is an occlusion of the main retinal vein, typically caused by thrombosis, and usually affects only one eye [3]. Branch retinal vein occlusion (BRVO) affects the peripheral veins in the retina and is typically caused by arteriosclerotic changes that lead to thrombosis [3, 4].

The goals of treatment for RVO are to reduce macular edema and improve vision. Recommended treatment options for patients with CRVO or BRVO include dexamethasone intravitreal implant and intravitreal injection of anti-vascular endothelial growth factor (aVEGF) therapies, such as rani-bizumab, aflibercept, or bevacizumab [5-9]. Laser photocoagulation is also an option for patients with BRVO [5]. An important consideration in the use of intravitreal aVEGF therapy is the frequency of dosing, with available therapies typically administered at 4-week intervals during the initial treatment period [6-9]. Thus, there is a need for treatment options with a longer interval between doses [10].

Dexamethasone intravitreal implant (OZURDEX®) is a sterile, degradable implant that is inserted into the vitreous, offering a therapeutic option with extended dosing intervals [11]. In patients with RVO, a single injection of dexamethasone implant 700 µg has been shown to improve best-corrected visual acuity (BCVA) and reduce central retinal thickness (CRT). In a randomized, double-blind, multicenter, sham-controlled, phase III study of dexamethasone intravitreal implant in patients with macular edema secondary to RVO in China, a single dexamethasone implant provided rapid improvement in BCVA, with improvements in visual and anatomic outcomes maintained for 3 to 4 months after a single implant [12]. Similar results were observed in a prospective, observational, post-marketing surveillance study in South Korea on patients with macular edema following BRVO or CRVO, with the maximum improvement in BCVA observed at 2 months and efficacy maintained in some subgroups for up to 6 months [13]. Re-treatment with a second implant at 6 months in a clinical trial setting has also demonstrated

overall similar efficacy and safety to the initial implant, with the notable exception of increased incidence of cataracts [14]. Evaluation of real-world treatment in a post-marketing surveillance study in Europe showed a median dosing interval of 6.2 months [15].

Dexamethasone implant is the first approved intravitreal injection for RVO in China, and is licensed for the treatment of macular edema following BRVO or CRVO [16]. Here, we report a post-approval, real-world study conducted in Chinese clinical settings to evaluate the efficacy and safety of dexamethasone implant 700  $\mu g$  in previously untreated patients with macular edema due to BRVO or non-ischemic CRVO.

#### 2. MATERIALS AND METHODS

## 2.1. Study Design

This multicenter, open-label, post-approval study (YANG TZE Study; NCT03908307) was conducted in Chinese clinical settings to evaluate the safety and efficacy of dexamethasone implant  $700~\mu g$  in previously untreated patients with macular edema due to RVO. Enrolled patients were followed up for 12 months after the first injection, during which time additional injections could be administered based on the investigator's clinical judgement (Fig. 1).

Dexamethasone implant was administered according to the approved product label in China and performed using a sterile technique. Patients were monitored for the elevation of intraocular pressure (IOP) and endophthalmitis, following each site's standard of practice. Additional monitoring could include checks for perfusion of the optic nerve head immediately after the injection, tonometry within 30 min following the injection, and biomicroscopy between 2 and 7 days following the injection. Patients were instructed to report any symptoms suggestive of endophthalmitis (eye pain, swollen eyelid, redness of the eye, photophobia, or ocular discharge) without delay [17]. Based on the investigator's opinion, additional injections were considered for responding patients who demonstrated visual acuity loss. The recommended retreatment interval was no less than 4 months at any point in the study.

This study was conducted in accordance with the Ethical Principles for Medical Research Involving Human Subjects reported in the Declaration of Helsinki. All study-related documents were reviewed and approved by independent ethics committees and/or institutional review boards of each study center (Table **S1**). All patients signed informed consent forms before entering the study.

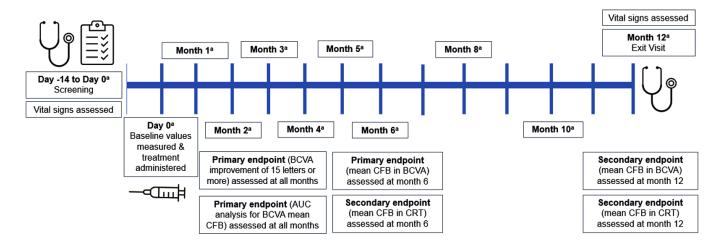

Fig. (1). Study design.

<sup>a</sup>BCVA (Early Treatment of Diabetic Retinopathy Study), optical coherence tomography, biomicroscopy, intraocular pressure measurement, and ophthalmoscopy were carried out at all visits.

Abbreviations: AUC, area under the curve; BCVA, best-corrected visual acuity; CFB, change from baseline; CRT, central retinal thickness.

## 2.2. Patients

Included patients were previously untreated men or women  $\geq$  18 years old, with a diagnosis of macular edema due to BRVO or non-ischemic CRVO of less than 3 months' duration. Patients must have had a retinal thickness  $\geq$  300  $\mu$ m as determined by the investigator, assessed by spectral-domain optical coherence tomography in the central 1-mm macular subfield, and a BCVA score of 19 to 73 letters (approximately 20/400 to 20/40 Snellen equivalent) in the treatment eye, measured by Early Treatment Diabetic Retinopathy Study (ETDRS) [18]. Women of childbearing potential provided a negative urine pregnancy test at the baseline visit.

Patients with uncontrolled systemic disease, presence/ history of any ocular condition that affected visual acuity other than macular edema, and prior intraocular surgery, laser photocoagulation, intraocular injection, or periocular steroid injection within 3 months prior to study entry were excluded. Patients with a history of IOP elevation in response to steroid treatment that required IOP-lowering treatment, resulted in an increase in IOP > 10 mmHg from pre-dose or resulted in IOP > 25 mmHg were also excluded.

## 2.3. Study Endpoints

The primary efficacy endpoints were mean change from baseline (CFB; defined as day 0 when the first dose of study medication was administered) in BCVA at the 6<sup>th</sup> month, the proportion of patients with a BCVA improvement of 15 letters or more compared with baseline, and area under the curve (AUC) of average CFB in BCVA (Fig. 1).

Secondary efficacy endpoints included mean CFB in BCVA after the first follow-up visit, at each injection, and at the 12<sup>th</sup> month, mean CFB in CRT at months 6 and 12, mean number of injections during the 12-month study, and

time to second and third injections. Safety endpoints included the nature, frequency, and severity of adverse events (AEs), including changes in IOP, biomicroscopy, ophthalmoscopy, and vital signs (blood pressure and pulse rate).

## 2.4. Statistical Analysis

Given that BRVO is 4-6 times more prevalent than CRVO [19], the target enrolment ratio was 4:1 for BRVO:CRVO patients. The enrolled set included all enrolled patients. The safety set included patients who were administered at least one injection. The evaluable set comprised all patients who received one injection and had at least one assessment for the primary efficacy endpoints.

All statistical tests were two-sided hypothesis tests performed at the 5% level of significance for main effects. All confidence intervals (CIs) were two-sided 95% CIs unless stated otherwise. Changes from baseline were analyzed using one-sample t-tests at a 5% level of significance, and the corresponding p-values were reported. All summary tables used only the measurements of the study eye.

Safety outcomes were tabulated by observing the nature, severity, and frequency of AEs throughout the study, as well as changes in vital signs, IOP, biomicroscopy, and ophthalmoscopy. Safety data were summarized descriptively.

Enrollment of 150 treatment eyes was originally targeted to allow for a sample size of 120 eyes, assuming a 20% dropout rate. The study size was re-evaluated in the context of COVID-19 restrictions to allow for a total enrollment of 70 patients (assuming 54 completers, comprising 43 patients with BRVO and 11 patients with CRVO), which was calculated to provide 85% power to detect a treatment effect for mean  $\pm$  standard deviation (SD) CFB in BCVA of 3  $\pm$  10 letters.

#### 3. RESULTS

#### 3.1. Demographics and Interventions

In total, 70 patients were enrolled at nine study sites in China and received the first dose of study treatment between July 2019 and October 2020. A total of 64 patients (91.4%) completed 12 months of follow-up, while 6 (8.6%) discontinued before 12 months (three due to physician decision and one each due to an AE of vitreous hemorrhage, patient withdrawal, and unknown reason). The last patient completed the study in September 2021.

The demographics and characteristics of the enrolled population, as well as details of study interventions, are shown in Table 1. In the BRVO subgroup, the median age was 56 years (range 29-83), 24 patients were female (53.3%), and the left eye was studied in 25 patients (55.6%). In the CRVO subgroup, the median age was 57 years (range, 28-74), 13 patients were female (52.0%), and the left eye was studied in nine patients (36.0%). The mean number of injections was 2.2 in the BRVO subgroup and 2.4 in the

CRVO subgroup. The overall patient population had a median age of 56 years (range 28-83), and 37 patients were female (52.9%). Primary diagnosis was BRVO in 45 patients (64.3%) and CRVO in 25 patients (35.7%). Patients received a mean of 2.3 dexamethasone implant injections, with 21 (30.0%), 17 (24.3%), 24 (34.3%), and eight (11.4%) patients receiving one, two, three, and four injections, respectively. The mean times from the first to second, second to third, and first to third injection were 137 days, 123 days, and 241 days, respectively.

## 3.2. Efficacy

### 3.2.1. Primary Endpoints

BCVA was significantly improved from baseline at month 6 in the overall population, with a mean  $\pm$  SD CFB of 10.3  $\pm$  12.1 letters (p < 0.001). BCVA improved in both the BRVO and CRVO subgroups, with mean  $\pm$  SD CFB of 12.0  $\pm$  10.2 letters (p < 0.001) and 7.0  $\pm$  14.8 letters (p = 0.039), respectively (Table 2).

Table 1. Baseline characteristics and study interventions.

- Characteristic	Dexamethasone Intravitreal Implant 700 μg			
	BRVO (n = 45)	CRVO (n = 25)	Overall (N = 70)	
Age, years	-	-	-	
Mean ± SD	56.5 ± 10.2	56.2 ± 11.5	56.4 ± 10.6	
Median (range)	56.0 (29-83)	57.0 (28-74)	56.0 (28-83)	
Sex, n (%)	-	-	-	
Male	21 (46.7)	12 (48.0)	33 (47.1)	
Female	24 (53.3)	13 (52.0)	37 (52.9)	
Primary diagnosis, n (%)	-	-	-	
BRVO	-	-	45 (64.3)	
CRVO	-	-	25 (35.7)	
Ethnicity, n (%)	-	-	-	
Chinese	45 (100)	25 (100)	70 (100)	
Study eye, n (%)	-	-	-	
Left	25 (55.6)	9 (36.0)	34 (48.6)	
Right	20 (44.4)	16 (64.0)	36 (51.4)	
Number of injections, n	-	-	-	
Mean ± SD	$2.2 \pm 0.9$	2.4 ± 1.2	2.3 ± 1.0	
Median (range)	2 (1-4)	3 (1-4)	2 (1-4)	
Number of injections, n patients (%)	-	-	-	
1	13 (28.9)	8 (32)	21 (30.0)	
2	13 (28.9)	4 (16)	17 (24.3)	
3	16 (35.6)	8 (32)	24 (34.3)	
4	3 (6.7)	5 (20)	8 (11.4)	
Time from first injection to second injection, days	-	-	-	
n	32	17	49	
Mean ± SD	136.2 ± 46.1	138.6 ± 51.4	137.0 ± 47.5	
Median (range)	125 (91-311)	126 (85-238)	126 (85-311)	
Time from second injection to third injection, days	-	-	-	
n	19	13	32	
Mean ± SD	126 ± 32.7	119.4 ± 29.0	123.3 ± 30.9	
Median (range)	122 (86-210)	119 (86-180)	119 (86-210)	
Time from first injection to third injection, days	-	-	-	
n	19	13	32	
Mean ± SD	245.5 ± 41.7	234.4 ± 47.8	241.0 ± 43.9	
Median (range)	249 (184-308)	241 (182-308)	245 (182-308)	

Abbreviations: BRVO, branch retinal vein occlusion; CRVO, central retinal vein occlusion; N, total number of patients; n, number of patients assessed in the visit; SD, standard deviation.

Table 2. Summary of best-corrected visual acuity at month 6 (primary efficacy endpoint) and month 12 (secondary efficacy endpoint) and CFB (by retinal vein occlusion subtype and overall).

-	Dexa	Dexamethasone Intravitreal Implant 700 μg			
Outcome	BRVO (n = 45)	CRVO (n = 25)	Overall (N = 70)		
Baseline					
n	45	25	70		
Mean ± SD	57.8 ± 12.3	54.2 ± 14.3	56.5 ± 13.1		
Median (range)	62.0 (23 to 73)	59.0 (23 to 72)	60.0 (23 to 73)		
6 months					
n	42	22	64		
Mean ± SD	69.5 ± 13.5	62.1 ± 19.7	66.9 ± 16.1		
Median (range)	73.5 (31 to 87)	69.0 (23 to 86)	72.5 (23 to 87)		
CFB	-	-	-		
Mean ± SD	$12.0 \pm 10.2$	7.0 ± 14.8	10.3 ± 12.1		
95% CI <sup>a</sup>	(8.8 to 15.2)	(0.4 to 13.5)	(7.3 to 13.3)		
$H_0$ : Mean change = 0, $p^a$	< .001	.039	< .001		
Median (range)	12.0 (-7 to 32)	9.5 (-34 to 24)	11.5 (-34 to 32)		
Improved patients <sup>b</sup> , n (%)	-	-	-		
1-5 letters	6 (13.3)	2 (8.0)	8 (11.4)		
6-10 letters	6 (13.3)	4 (16.0)	10 (14.3)		
11-15 letters	8 (17.8)	2 (8.0)	10 (14.3)		
15 letters or more	16 (35.6)	8 (32.0)	24 (34.3)		
12 months	•	•			
n	42	22	64		
Mean ± SD	69.5 ± 13.1	61.8 ± 19.3	66.9 ± 15.8		
Median (range)	71.0 (39 to 88)	66.5 (22 to 88)	70.5 (22 to 88)		
CFB	-	-	-		
Mean ± SD	11.6 ± 11.2	8.5 ± 13.7	10.5 ± 12.1		
95% CI <sup>a</sup>	(8.1 to 15.1)	(2.4 to 14.5)	(7.5 to 13.5)		
$H_0$ : Mean change = 0, $p^a$	< .001	.009	< .001		
Median (range)	10.5 (-7 to 35)	10.0 (-18 to 28)	10.0 (-18 to 35)		
Improved patients <sup>b</sup> , n (%)	-	-	-		
1-5 letters	10 (22.2)	3 (12.0)	13 (18.6)		
6-10 letters	5 (11.1)	3 (12.0)	8 (11.4)		
11-15 letters	7 (15.6)	1 (4.0)	8 (11.4)		
15 letters or more	16 (35.6)	10 (40.0)	26 (37.1)		

**Abbreviations:** BRVO, branch retinal vein occlusion; CFB, change from baseline; CI, confidence interval; CRVO, central retinal vein occlusion; H<sub>0</sub>, null hypothesis; N, total number of patients; n, number of patients assessed in the visit; SD, standard deviation. <sup>a</sup>95% CI and *p*-value were computed using a one-sample *t*-test. <sup>b</sup>Best-corrected visual acuity improvement was measured as Early Treatment Diabetic Retinopathy Study letter scores compared with baseline.

Improvement in BCVA of 15 letters or more was reported in 34.3% of patients in the overall population at the month 6 and 37.1% of patients at the month 12. Improvements in the BRVO and CRVO subgroups were consistent with the overall population, with improvement in BCVA of 15 letters or more in 35.6% of patients in the BRVO subgroup and 32.0% of patients in the CRVO subgroup at month 6 and 35.6% and 40.0%, respectively, at month 12. Overall, AUC for mean CFB in BCVA increased throughout the study, with significant differences from baseline at all time points (all p < 0.001).

## 3.2.2. Secondary Endpoints

The mean ± SD CFB in BCVA in the overall population, BRVO subgroup, and CRVO subgroup at the month 12 was

 $10.5 \pm 12.1$ ,  $11.6 \pm 11.2$ , and  $8.5 \pm 13.7$ , respectively (Table 2). Increases from baseline were statistically significant at all time points from 1 month in both the BRVO and CRVO subgroups (all p < 0.05), except for the month 3 in the CRVO subgroup (p = 0.304). The magnitude of increase from baseline was slightly higher in the BRVO subgroup than in the CRVO subgroup from month 3 onward (Fig. 2A).

The mean  $\pm$  SD CFB in CRT in the overall population was  $-236.5 \pm 221.6 \, \mu m$  at month 6 and  $-290.5 \pm 208.2 \, \mu m$  at month 12. Although fluctuations were observed, mean CFB in CRT ranged from  $-208.8 \, \mu m$  to  $-355.4 \, \mu m$  throughout the study. Reductions from baseline in CRT were significant at all time points (all p < 0.001; Fig. 2B).

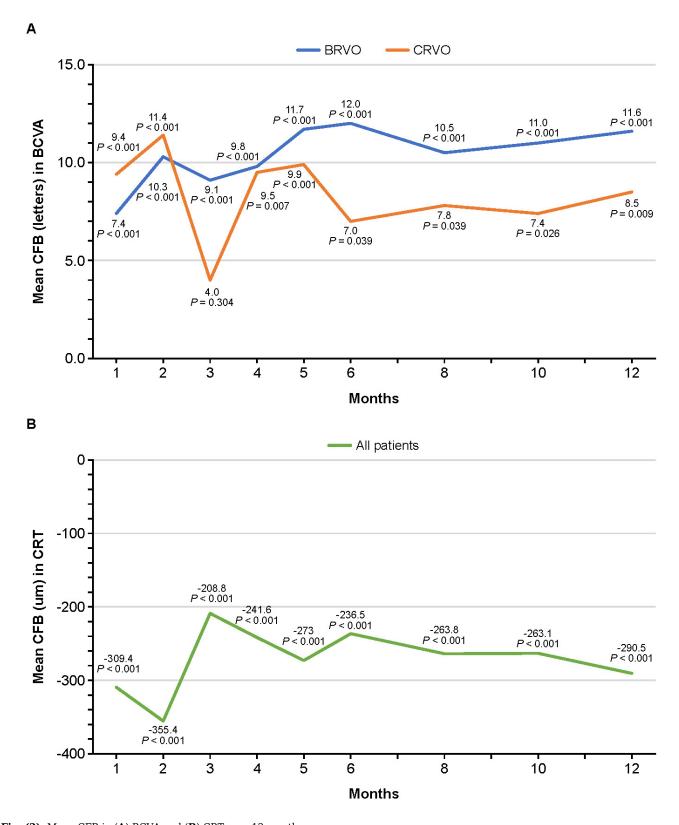

Fig. (2). Mean CFB in (A) BCVA and (B) CRT over 12 months.

Abbreviations: BCVA, best-corrected visual acuity; BRVO, branch retinal vein occlusion; CFB, change from baseline; CRT, central retinal thickness; CRVO, central retinal vein occlusion.

Table 3. Summary of TEAEs related to study treatment by system organ class and preferred term.

System Organ Class and Preferred Term	Dexamethasone Intravitreal Implant 700 $\mu$ g (N = 70)		
	Patients, n (%)	Events, n	
Any TEAE related to study treatment	33 (47.1)	69	
Investigations	26 (37.1)	42	
Intraocular pressure increased	26 (37.1)	42	
Eye disorders	16 (22.9)	27	
Conjunctival hemorrhage	4 (5.7)	5	
Cataract	4 (5.7)	4	
Posterior capsule opacification	4 (5.7)	4	
Cataract nuclear	3 (4.3)	3	
Ocular hypertension	2 (2.9)	3	
Macular fibrosis	2 (2.9)	2	
Asthenopia	1 (1.4)	1	
Conjunctival hyperemia	1 (1.4)	1	
Dry eye	1 (1.4)	1	
Macular hole	1 (1.4)	1	
Ocular hyperemia	1 (1.4)	1	
Xerophthalmia	1 (1.4)	1	

Note: If a patient experienced more than one event in a given System Organ Class, that patient was only counted once. If a patient experienced more than one event with a given Preferred Term, that patient was counted only once. Events were coded using MedDRA version 24.0.

**Abbreviations:** MedDRA, Medical Dictionary for Regulatory Activities; N, total number of patients; n, number of patients or events in the specified category; TEAE, treatment-emergent adverse event.

## 3.3. Safety

Overall, AEs were reported in 49 patients (70.0%). Treatment-emergent AEs (TEAEs) were reported in 48 patients (68.6%), including injection-site TEAEs in 29 patients (41.4%). TEAEs were considered to be treatment-related in 33 patients (47.1%). In total, 132 TEAEs were reported during the study, most of which were mild (90/132 events) or moderate (36/132 events), with six severe TEAEs reported in five patients. One patient (1.4%) discontinued treatment due to a TEAE of vitreous hemorrhage. Of the 132 TEAE events reported, 103 resolved without sequelae. At the time of the last follow-up, 22 events were unresolved, of which eight were treatment-related (three nuclear cataracts, two cataracts, two increased IOP, and one posterior capsule opacification). Further, six events were resolved, and one event was resolved with sequelae.

The most common TEAEs were increased IOP (26 patients, 37.1%), conjunctival hemorrhage, and dry eye (both five patients each, 7.1%). IOP was the most common treatment-related TEAE, with all events considered to be related to study treatment. TEAEs of cataract or nuclear cataracts, were also reported in seven patients (10.0%) (Table 3). Seven patients (10.0%) experienced at least one injection-related TEAE, the most common being conjunctival hemorrhage (five patients, 7.1%). A total of 10 serious TEAEs were reported in seven patients (10.0%), with four events in two patients considered to be related to study treatment (cataract in one patient who had received four injections of study treatment, and cataract, macular fibrosis, and macular hole in a patient who had received a single injection of study treatment). No notable changes in vital sign parameters were reported during the study.

Dexamethasone implant was associated with significant increases from baseline in mean IOP at all time points (all p < 0.05; range 0.99 mmHg to 5.13 mmHg). No notable changes in ophthalmoscopy or biomicroscopy findings were observed during the study period.

## 4. DISCUSSION

Macular edema due to RVO has an estimated prevalence in China of 0.5%, with the highest prevalence in elderly people (2.1% and 2.8% in patients aged 60-69 and  $\geq$  70 years, respectively) [20, 21]. Inadequate treatment of RVO may have a significant negative impact on patient outcomes, and the need for multiple intravitreal injections is a potential barrier during the early stages of treatment.

In this real-world study in Chinese patients with macular edema due to RVO, dexamethasone intravitreal implant was associated with sustained improvements in BCVA and CRT and was well tolerated. Mean BCVA at months 6 and 12 was significantly improved from baseline in the overall study population (both p < 0.001), as well as in subgroups with BRVO (both p < 0.001) and CRVO (p < 0.039 and p < 0.01, respectively). Significant improvement from baseline in BCVA was reported at all time points throughout the study in both the BRVO and CRVO subgroups, with the exception of month 3 in the CRVO subgroup. A total of 34.3% of patients demonstrated an improvement in BCVA of 15 letters or more in the month 6, which was maintained at the month 12, with an improvement of 15 letters or more reported in 37.1% of patients. The proportion of patients with an improvement in BCVA of 15 letters or more was consistent across both the BRVO and CRVO subgroups. The AUC for mean change in BCVA increased throughout the study, with

significant increases from baseline at all visits (p< 0.001). Significant reductions in CRT were also observed, with a mean CFB of  $-290.5 \mu m$  at month 12.

The outcomes observed in the present analysis are consistent with previous reports of clinical trials and observational studies of dexamethasone intravitreal implants [12, 13]. In a phase III study in patients with macular edema secondary to RVO in China, a single injection of dexamethasone implant provided rapid improvement in BCVA, with a CFB of 15 letters or more in 35% of patients and a mean  $\pm$  SD improvement of 10.6  $\pm$  10.4 letters in the month 12 [12]. Similarly, dexamethasone implant improved BCVA in patients with macular edema due to RVO in a post-marketing surveillance study in South Korea [13].

Available data suggest that dexamethasone implant allows for less frequent dosing than intravitreal aVEGF therapy, while still achieving clinically meaningful improvement in functional and anatomical outcomes [6-9]. In the current study, patients received a mean of  $2.3 \pm 1.0$ injections over the 12-month study period, with 88.6% of patients receiving three injections or fewer. By contrast, studies evaluating as-needed dosing of aflibercept and ranibizumab suggest more frequent dosing than reported for dexamethasone implant. In the 1-year GALILEO study, patients receiving six doses of aflibercept at 4-weekly intervals followed by as-needed dosing received a mean total of 11.8 injections [22]. In the 1-year COPERNICUS study, patients received a mean of 2.7 injections of aflibercept during 28 weeks of as-needed treatment [23]. In the 1-year CRYSTAL study, patients receiving three doses of ranibizumab at 4-weekly intervals followed by asneeded treatment received a mean total of 8.1 injections [24]. Finally, in the 1-year CRUISE study, patients received a mean of 3.8 and 3.3 injections of ranibizumab 0.3 mg and 0.5 mg, respectively, during 6 months of asneeded treatment [25].

The long-term efficacy of dexamethasone implant and intravitreal aVEGF injection in patients with macular edema secondary to RVO were compared in a small (n =16), 5-year, retrospective real-world study, which found that both treatment options had similar long-term effects on visual acuity. Patients in the dexamethasone group received one implant for a minimum period of 6 months before re-evaluation, while patients in the aVEGF group received monthly injections of ranibizumab or conbercept for 3 months, followed by as-needed treatment. At the 5year follow-up, BCVA did not differ significantly between the dexamethasone and aVEGF groups (logMAR  $0.69 \pm$  $0.36 \text{ vs } 0.57 \pm 0.30$ , respectively; p = 0.574), and CRT was similar in both groups [26]. These data suggest that dexamethasone implant provided long-term improvement in retinal perfusion, but should be interpreted with caution owing to the limited sample size [26]. Dexamethasone implant has also shown beneficial effects in patients with deterioration in visual acuity on aVEGF therapies in a retrospective case series, with dexamethasone implant resulting in vision gains at 30 days [27].

The safety profile of dexamethasone implants in the current study was consistent with previous reports, with no unexpected AEs [12, 13, 15]. In a randomized phase III trial in China, the most common TEAE was increased IOP (29.5%), similar to the rate reported in the current study [12]. Increased IOP was also the most frequent AE in the South Korean post-marketing surveillance study, reported in 5.3% of patients [13]. A 2-year observational post-marketing study in patients with macular edema associated with RVO or non-infectious posterior segment uveitis in Europe did not identify any new safety concerns following extended treatment, with a low incidence of serious ocular AEs in treated eyes (2.4% of patients with RVO), the most common being cataract. Increased IOP was reported in 20.4% of patients with RVO and was considered to be a serious AE in one patient. Repeated treatment in the same eye was not associated with any new safety concerns [15].

Cataract development is a known AE associated with increasing dose and duration of corticosteroid treatment [11-14]. In the current study, TEAEs of cataract or nuclear cataract were reported in seven patients (10.0%), with all events considered to be treatment-related; one patient had received a single injection of study treatment, three patients had received three injections, and three patients had received four injections. Cataract TEAEs were reported in two patients (0.9%) in a 6-month randomized phase III trial in China and in a single patient (0.1%) in the South Korean post-marketing surveillance study [12, 13]. In a 2-year post-marketing surveillance study in Europe, cataract formation and progression were reported in 20.0% and 19.2% of patients in the overall population, and patients who received more than two dexamethasone injections had a higher incidence of cataract formation compared with patients who had received one or two injections (24.7% vs. 17.7% baseline phakic eyes) [15]. In a 2-year observational study of patients who received more than two dexamethasone implants, cataract was the most frequently reported AE, occurring in 53.9% (96/178) baseline phakic eyes [11].

This study is subject to several limitations, most notably the reduction in the planned patient enrolment from 150 to 70 patients due to COVID restrictions. However, the 64 patients who completed the study exceeded the estimate of 54 patients used in the revised statistical assumptions. The study was also limited to a 12-month follow-up period, and evaluation of treatment durations of 24 months or longer in future studies would be useful to inform clinical practice.

#### CONCLUSION

In conclusion, this real-world clinical study demonstrated the efficacy and safety of dexamethasone intravitreal implant 700  $\mu g$  in previously untreated Chinese patients with macular edema due to RVO. Patients demonstrated sustained improvement in visual acuity for up to 1 year, and the observed safety profile was consistent with previous reports, with most patients requiring two implants or fewer.

## **AUTHORS' CONTRIBUTIONS**

The authors confirm their contribution to the paper as follows: P.W., J.M.: Study conception and design; K.L., W.C.,

Y.C., Y.C., M.H., W.L., X.M., W.W., H.X., X.X.: Data collection; D.O., P.W., J.J.: Analysis and interpretation of results; D.O., P.W., J.M.: Draft manuscript. All authors reviewed the results and approved the final version of the manuscript.

#### LIST OF ABBREVIATIONS

BCVA = Best-corrected visual acuity

CFB = Change from baseline

CRVO = Central retinal vein occlusion

aVEGF = Anti-vascular endothelial growth factor

CRT = Central retinal thickness

IOP = Intraocular pressure

ETDRS = Early Treatment Diabetic Retinopathy Study

# ETHICS APPROVAL AND CONSENT TO PARTICIPATE

All study-related documents were reviewed and approved by independent ethics committees and/or institutional review boards of each study center. The study was approved by the ethics committee of Shanghai General Hospital with approval number 2019[244].

#### **HUMAN AND ANIMAL RIGHTS**

All procedures performed in studies involving human participants were in accordance with the ethical standards of institutional and/or research committee and with the 1975 Declaration of Helsinki, as revised in 2013.

#### CONSENT FOR PUBLICATION

All patients signed informed consent forms before entering the study. Written consent was obtained from the study participants.

#### STANDARDS OF REPORTING

STROBE guidelines were followed.

## AVAILABILITY OF DATA AND MATERIALS

The data that support the findings of this study can be requested. For more information, please visit the following link: https://vivli.org/ourmember/abbvie/.

## **FUNDING**

None.

## CONFLICT OF INTEREST

Financial arrangements of the authors with companies whose products may be related to the present report are listed as declared by the authors: WW, KL, WC, Y.Ch, Y.Cu, MH, WL, XX, HX, and XM have nothing to disclose. DO, JM, and PW are employees of AbbVie and may hold AbbVie stock.

#### ACKNOWLEDGEMENTS

The authors would like to acknowledge the support provided by Sam Ffrench-Mullen and Tina Allen, BSc, of Spark (a division of Prime, New York, USA), funded by AbbVie, USA.

#### SUPPLEMENTARY MATERIALS

Supplementary material is available on the Publisher's website.

#### REFERENCES

- Kohli P, Patel BC. Macular Edema. Treasure Island (FL): StatPearls Publishing 2023.
- [2] Macular Edema. 2022. Available from: https://www.nei.nih.gov/ learn-about-eye-health/eye-conditions-and-diseases/macularedema
- [3] Blair K, Czyz CN. Central Retinal Vein Occlusion. Treasure Island (FL): StatPearls Publishing 2023.PMID: 30252241
- [4] Noma H, Yasuda K, Shimura M. Cytokines and the pathogenesis of macular edema in branch retinal vein occlusion. J Ophthalmol 2019; 2019: 1-9.
  - http://dx.doi.org/10.1155/2019/5185128 PMID: 31191997
- [5] Clinical guidelines: Retinal vein occlusion. 2022. Available from: https://www.rcophth.ac.uk/wp-content/uploads/2015/07/Retinal-Ve in-Occlusion-Guidelines-Executive-Summary-2022.pdf
- [6] LUCENTIS® prescribing information. 2018. Available from: https://www.accessdata.fda.gov/drugsatfda\_docs/label/2018/1251 56s117lbl.pdf
- [7] EYLEA® prescribing information. 2023. Available from: https://www.accessdata.fda.gov/drugsatfda\_docs/label/2023/1253 87s075lbl.pdf
- [8] Hykin P, Prevost AT, Vasconcelos JC, et al. Clinical effectiveness of intravitreal therapy with ranibizumab vs aflibercept vs bevacizumab for macular edema secondary to central retinal vein occlusion: A randomized clinical trial. JAMA Ophthalmol 2019; 137(11): 1256-64.
  - $\label{eq:http://dx.doi.org/10.1001/jamaophthalmol.2019.3305} \qquad \text{PMID} \\ 31465100 \qquad \qquad \text{PMID} \\$
- [9] Scott IU, VanVeldhuisen PC, Ip MS, et al. Effect of bevacizumab vs aflibercept on visual acuity among patients with macular edema due to central retinal vein occlusion: The SCORE2 randomized clinical trial. JAMA 2017; 317(20): 2072-87. http://dx.doi.org/10.1001/jama.2017.4568 PMID: 28492910
- [10] Singer M, Jansen M, Tyler L, et al. Long-term results of combination therapy using anti-VEGF agents and dexamethasone intravitreal implant for retinal vein occlusion: An investigational case series. Clin Ophthalmol 2016; 11: 31-8. http://dx.doi.org/10.2147/OPTH.S119373 PMID: 28031700
- [11] OZURDEX® prescribing information. 2022. Available from: https://www.accessdata.fda.gov/drugsatfda\_docs/label/2022/0223 15Orig1s016lbl.pdf
- [12] Li X, Wang N, Liang X, et al. Safety and efficacy of dexamethasone intravitreal implant for treatment of macular edema secondary to retinal vein occlusion in Chinese patients: Randomized, sham-controlled, multicenter study. Graefes Arch Clin Exp Ophthalmol 2018; 256(1): 59-69. http://dx.doi.org/10.1007/s00417-017-3831-6 PMID: 29119239
- [13] Kim MS, Choi J, Lee HD, Woo SJ. Dexamethasone intravitreal implant for the treatment of macular edema following retinal vein occlusion: Post hoc analysis of post-marketing surveillance data in the real-world setting in Korea. Clin Ophthalmol 2021; 15: 3623-36. http://dx.doi.org/10.2147/OPTH.S302014 PMID: 34475750
- [14] Haller JA, Bandello F, Belfort R Jr, et al. Dexamethasone intravitreal implant in patients with macular edema related to branch or central retinal vein occlusion twelve-month study results. Ophthalmology 2011; 118(12): 2453-60. http://dx.doi.org/10.1016/j.ophtha.2011.05.014 PMID: 21764136
- [15] Tufail A, Lightman S, Kamal A, et al. Post-marketing surveillance study of the safety of dexamethasone intravitreal implant in patients with retinal vein occlusion or noninfectious posterior segment uveitis. Clin Ophthalmol 2018; 12: 2519-34. http://dx.doi.org/10.2147/OPTH.S181256 PMID: 30584271

- [16] Allergan receives approval for OZURDEX® (dexamethasone intravitreal implant 0.7 mg) in China for the treatment of retinal vein occlusion (RVO). 2017. Available from: https://www.prnews wire.com/news-releases/allergan-receives-approval-for-ozurdex-dexamethasone-intravitreal-implant-07-mg-in-china-for-the-treatment-of-retinal-vein-occlusion-rvo-300545303.html#:~:text=%22As%20a%20result%20of%20its, unmet%20medical%20needs%20in%20China
- [17] Simakurthy S, Tripathy K. Endophthalmitis. Treasure Island (FL): StatPearls Publishing 2023.
- [18] Photocoagulation for diabetic macular edema. Early Treatment Diabetic Retinopathy Study report number 1. Early Treatment Diabetic Retinopathy Study research group. Arch Ophthalmol 1985; 103(12): 1796-806. http://dx.doi.org/10.1001/archopht.1985.01050120030015 PMID: 2866759
- [19] Kolar P. Risk factors for central and branch retinal vein occlusion: A meta-analysis of published clinical data. J Ophthalmol 2014; 2014: 1-5. http://dx.doi.org/10.1155/2014/724780 PMID: 25009743
- [20] Jonas JB, Xu L, Wang YX. The Beijing Eye Study. Acta Ophthalmol 2009; 87(3): 247-61. http://dx.doi.org/10.1111/j.1755-3768.2008.01385.x PMID: 19426355
- [21] Wang Q, Yang J, Jonas JB, et al. Prevalence of retinal vein occlusions and estimated cerebrospinal fluid pressure: The Kailuan Eye Study. Eye Brain 2021; 13: 147-56. http://dx.doi.org/10.2147/EB.S290107 PMID: 34045911
- [22] Korobelnik JF, Holz FG, Roider J, et al. Intravitreal aflibercept

- injection for macular edema resulting from central retinal vein occlusion: One-year results of the phase 3 GALILEO study. Ophthalmology 2014; 121(1): 202-8.
- http://dx.doi.org/10.1016/j.ophtha.2013.08.012 PMID: 24084497
- [23] Brown DM, Heier JS, Clark WL, et al. Intravitreal aflibercept injection for macular edema secondary to central retinal vein occlusion: 1-year results from the phase 3 COPERNICUS study. Am J Ophthalmol 2013; 155(3): 429-437.e7. http://dx.doi.org/10.1016/j.ajo.2012.09.026 PMID: 23218699
- [24] Larsen M, Waldstein SM, Boscia F, et al. Individualized ranibizumab regimen driven by stabilization criteria for central retinal vein occlusion: Twelve-month results of the CRYSTAL study. Ophthalmology 2016; 123(5): 1101-11. http://dx.doi.org/10.1016/j.ophtha.2016.01.011 PMID: 26896124
- [25] Campochiaro PA, Brown DM, Awh CC, et al. Sustained benefits from ranibizumab for macular edema following central retinal vein occlusion: Twelve-month outcomes of a phase III study. Ophthalmology 2011; 118(10): 2041-9. http://dx.doi.org/10.1016/j.ophtha.2011.02.038 PMID: 21715011
- [26] Zhang M, Liu Y, Song M, et al. Intravitreal dexamethasone implant has better retinal perfusion than anti-vascular endothelial growth factor treatment for macular edema secondary to retinal vein occlusion: A five-year real-world study. Ophthalmic Res 2022; 66(1): 247-58. http://dx.doi.org/10.1159/000527447 PMID: 36215955
- [27] Yap TE, Husein S, Miralles de Imperial-Ollero JA, Colizzi B, Cordeiro MF, Younis S. The efficacy of dexamethasone implants following anti-VEGF failure for macular oedema in retinal vein occlusion. Eur J Ophthalmol 2021; 31(6): 3214-22. http://dx.doi.org/10.1177/1120672120978355 PMID: 33356550