Long-Term Survivors with Metastatic Uveal Melanoma

Dominic M. Buzzacco^{§,1}, Mohamed H. Abdel-Rahman^{§,1,2}, Stanley Park¹, Frederick Davidorf¹, Thomas Olencki³ and Colleen M. Cebulla^{*,1}

¹Department of Ophthalmology and Vision Science, The Ohio State University, Columbus, Ohio, USA

²Department of Internal Medicine, Division of Human Genetics, The Ohio State University, Columbus, Ohio, USA

³Department of Hematology Oncology, The Ohio State University, Columbus, Ohio, USA

Abstract: *Background*: To report the tumor, patient, and treatment characteristics of long-term metastatic uveal melanoma survivors.

Methods: A non-comparative, retrospective case series of patients from a single institution surviving >24 months with metastatic uveal melanoma (UM).

Results: Nine patients met the study criteria and their charts were reviewed. The mean age at diagnosis of UM was 44.1 years (SD +/- 14.4 years). Initial treatment modalities included enucleation (67%), brachytherapy (22%), and proton beam radiation (11%). The average time from primary tumor diagnosis to detection of metastasis was 125.9 months (SD +/- 95 months). The most common location for initial metastasis was the liver. All patients underwent treatment for metastatic disease including systemic therapy, surgical resection, and isolated hepatic perfusion. The majority of patients received treatment with a tyrosine kinase inhibitor (sorafenib, sunitinib, and/or imatinib). The median survival with metastasis was 51 months (range 27-123 months). Patients had a long disease-free interval before presentation of metastatic disease.

Conclusions: A small subset of patients with metastatic UM has prolonged survival. Identification of these patients may be helpful for future clinical trial design.

Keywords: Tumor, uveal melanoma, metastasis, alanine transaminase, transpupillary thermal therapy and chemotherapy.

INTRODUCTION

Melanoma of the uveal tract is the most common primary intraocular tumor in adults [1]. Despite advances in treatment of the primary tumor [2-4], there are currently no successful treatment options for metastatic UM. In the Collaborative Ocular Melanoma Study, metastatic spread of the primary tumor occurred in 25% of patients at 5 years and 34% of patients by 10 years [5]. The most common site of initial metastatic spread is the liver, followed by lung and soft tissue sites [6].

Prognosis for metastatic uveal melanoma is poor with 1year overall mortality of 80 - 87% [5, 7], increasing to 92% at 2 years [5]. A more recent study has reported lower estimated 1-year mortality, closer to 50%, and identified a subset of long-surviving patients with metastatic UM [8]. Factors significantly associated with long survival in that series included patient age younger than 60, increased time to presentation of metastatic disease, initial presentation in lung or soft tissue, treatment with surgery or intrahepatic therapy, and female gender [8]. Very few studies have evaluated the characteristics of long survivors with uveal melanoma. Herein we report on the tumor characteristics, patient factors and treatment regimens of long survivors with UM at our institution.

MATERIALS AND METHODOLOGY

A retrospective chart review was performed of patients from The Ohio State University Medical Center who had a diagnosis of metastasis from uveal melanoma and a survival time of greater than 24 months since the detection of metastatic spread. Institutional review board approval was obtained and the study was performed in accordance with the ethical standards laid down in the Declaration of Helsinki. Nine patients fit the criteria of long survivors. Records were reviewed for the following information: age at diagnosis, sex, primary tumor height, primary tumor diameter, primary tumor location, primary tumor cell type, treatment modality of primary tumor, time to metastasis (disease-free interval), symptoms at diagnosis of metastatic spread, serum lactate dehydrogenase levels (LDH) levels and serum liver function tests (Aspartate Transaminase (AST), Alanine Transaminase (ALT), Alkaline Phosphatase (AP)), previous radiographic studies, location(s) of initial and secondary metastatic spread, treatment regimen(s) of metastatic disease, response to metastatic treatment, and length of survival with metastasis.

^{*}Address correspondence to this author at the Department of Ophthalmology and Vision Science, The Ohio State University, 915 Olentangy River Road, Suite 5000, Columbus, Ohio 43212, USA; Tel: 614-652-2600; Fax: 614-652-2610; E-mail: colleen.cebulla@osumc.edu

[§]These authors contributed equally to the manuscript.

RESULTS

Patient Characteristics

The mean age at diagnosis of primary uveal melanoma was 44.1 years (range 26-71 years, SD +/- 14.4 years). The mean age at diagnosis of metastatic disease was 54.6 years (range 29-79.4 years, SD +/- 16.4 years). Five/9 (55%) of the patients were male and four (45%) were female.

Primary Tumor Data

Primary tumor information was available for 8/9 patients. Primary tumor data on patient MM007 was not available as the primary tumor treatment occurred 23 years prior to metastasis and was managed at another facility. The average primary tumor height was 6.3 mm (range 2.0-13.7 mm) and the average maximal basal diameter was 12.4 mm (range 6-18 mm) (Table 1). Initial tumor stage by AJCC classification is listed in Table 1. Seven/9 patients (77%) had choroidal melanoma and one patient (11%) had iris/ciliary body melanoma. One patient developed a second primary uveal melanoma that was restricted to the choroid. Primary tumor cell type data were available in five patients and included mixed (3/5) and epithelioid (2/5). In two additional patients, the cell type of the metastasis was determined to be spindle cell. Three/5 patients had optic nerve infiltration and 2/5 had extrascleral extension.

Six/9 patients (67%) underwent enucleation as treatment for the primary tumor. Of those six patients, one initially had transpupillary thermal therapy (TTT). One patient received pre-enucleation orbital radiation for extrascleral extension. Two/9 patients (22%) underwent multiple modalities of therapy including TTT and brachytherapy with an iodine-125 plaque. One/9 patients (11%) had proton beam radiation.

Metastatic Data

The majority of long-survivors with metastatic UM (8/9, 89%) were asymptomatic at the time of detection of metastatic spread and had metastasis found on routine screening examinations. One patient had pneumonia at the time of detection of pulmonary metastasis.

Initial metastatic spread was noted to the liver in six patients (67%) and the lung in three patients (33%). Metastasis was confirmed either through fine needle aspiration in two patients with liver lesions and through local resection in all others. One patient also had initial metastasis to the breast as well as the lung (Table 2). Five/9 patients (55%) eventually developed metastasis in multiple locations, including liver, lung, bone, skin, and peritoneum. Of patients with initial metastasis to the liver, 5/6 patients had ≤ 3 lesions and one patient had ≥ 6 lesions (Table 2).

The average time from diagnosis of primary tumor to detection of metastasis was 125.9 months (range 17-273 months, SD +/- 95 months). Four out of the nine patients had >10 years and two had \geq 20 years between diagnosis of the primary tumor and detection of metastatic disease (Table 2).

Screening bloodwork (e.g., liver function tests (LFTs) and lactate dehydrogenase (LDH)) are relied upon by some clinicians to detect metastatic disease in uveal melanoma patients. Screening bloodwork was evaluated at the time of diagnosis of metastatic disease (Table 2). LDH data were available for 6/9 patients at the time of metastasis diagnosis. The average LDH at diagnosis was 170 U/L (range: 132-231 U/L, SD +/- 38 U/L), in the normal reference range (100-190 U/L). Interestingly, the patient with the highest LDH (231 U/L) underwent repeat testing one month later with a normal result (178), despite having a metastatic liver lesion

Patient	UM4033	MM0001	MM0002	UM5061	UM5043	MM0008	MM0007	MM0004	MM0005
Age Diagnosis	27	44	44	70	32	64	35	46	35
Sex	Male	Female	Male	Male	Female	Male	Female	Female	Female
Tumor Height (mm)	7.0	3.1	2.1 2.8 [1]	2.0	7.0	13.7	Unknown	11.4	Unknown
Tumor Diameter (mm)	18.0	9.0	10.5 10.0 [1]	6.0	15.6	18.0	Unknown	Unknown	Unknown
AJCC Stage	3	1	1, 1 [1]	1	3	4	Unknown	Unknown	Unknown
Tumor Location	Choroid	Choroid	Choroid	Iris/ Ciliary Body	Choroid	Choroid	Unknown	Choroid	Choroid
Cell Type	Mixed	Spindle [2]	Unknown	Mixed	Epithelioid	Epithelioid	Unknown	Mixed	Spindle [2]
Other Pathologic Features	None	None	None	Extrascleral Extension	Optic Nerve Infiltration	Optic Nerve Infiltration	None	Extrascleral Extension; Optic Nerve Infiltration	None
Primary Tumor Treatment	Enucleation	TTT; Brachytherapy	TTT; Brachytherapy	TTT; Enucleation	Enucleation	Enucleation	Enucleation	Enucleation; Orbital Radiation	Proton Beam Radiation

Table 1. Patient and Primary Tumor Characteristics

UM – Pathology specimen from primary uveal melanoma; MM – Pathology from metastatic tumor; AJCC – American Joint Committee on Cancer; TTT- Transpupillary thermal therapy; 1- Second primary choroidal melanoma; 2 – Histopathology from metastatic lesion.

Patient	UM4033	MM0001	MM0002	UM5061	UM5043	MM0008	MM0007	MM0004	MM0005
Time to Metastasis (Months)	25	177	94	56	17	185	273	66	240
Survival with Mets (Months)	40	97 (a)	51 (a)	71	27	30	123	49	52(a)
Initial Metastasis Location	Liver	Liver	Liver	Liver	Liver	Lung	Lung; Breast	Liver	Lung
Additional Met Locations	None	Skin; Peritoneum; Lung	None	Bone	Lung	None	Liver; Bone	Bone, adrenal	None
Initial # Hepatic Mets	3	3	1	1	>5	N/A	N/A	3	N/A
Systemic Chemo	TMZ	Taxol; Sorafenib+ Bevacizumab; Sunitinib;	None	TMZ; C/T; DTIC + Sorafenib; Sorafenib; CVD	TMZ; CVD	Imatinib	Sunitinib	C/T +/Sorafenib; Sorafenib	Abraxane; ANA773 Tosylate; Sunitinib
Other Treatment	IHP	IHP/GM-CSF; SR; IL-2, PD-1	SR	SR, IL-2	IL-2	StR	SR, TGF-β	SR	SR
Initial Response to Treatment	Stable Disease	Disease Regression	No Recurrence	Disease Regression	Disease Progression	Stable Disease	Disease Regression	Stable Disease	No Recurrence
LDH	144	155	231 (high)*	N/A	132	156	N/A	201 (high)	N/A
LFTs	AST 21;	AST 18;	AST 34;	AST 24;	AST 21;	N/A	AST 24;	AST 27;	N/A
	ALT 24	ALT 18;	ALT 33;	ALT 18;	ALT 26;	N/A	ALT 28;	ALT 34;	N/A
	AP 69	AP 44	AP 90	AP 72	AP 46	N/A	AP 87	AP 98	N/A

Table 2.	Metastasis Characteristics in	Long-Surviving Patients	s with Metastatic Uveal Melanom	na
	micustasis Characteristics in	Bong Bui iting I attents	, with mictastatic Oven micianon	

Liver function tests (LFTs) from time of first metastasis presentation: AST – Aspartate Transaminase (ref range: 5-34), ALT – Alanine Transaminase (8-35), AP – Alkaline Phosphatase (38-126); LDH- lactate dehydrogenase (100-190U/L); Other Treatments: IHP – Isolated hepatic perfusion, SC – Systemic Chemotherapy, SR – Surgical Resection, StR – Stereotactic radiotherapy; Biotherapies: Granulocyte-Macrophage Colony Stimulating Factor (GM-CSF), Interleukin 2 (IL-2), Programmed death 1 (PD-1) monoclonal antibody vaccine, Transforming Growth Factor β(TGF-β), and ANA773 Tosylate (Toll-Like Receptor-7 Agonist); Systemic chemo regimens: Temozolomide (TMZ), Paclitaxel (Taxol), Carboplatin + Paclitaxel (C/T), Cisplatin + Vinblastine + Dacarbazine (CVD), Dacarbazine (DTIC), Albumin-Bound Paclitaxel (Abraxane). *LDH level was in normal range (178) one month later with no intervention.

measuring 1.8×1.5 cm on CT scan (individual MM0002, Table 2). Other liver function tests were available for 7/9 patients and were found to be within normal limits in all patients (Table 2).

All nine patients underwent treatment for metastatic disease (Table 2). Initial treatment modalities for metastatic disease included systemic chemotherapy or biotherapy in 8/9 (89%), surgical resection in 6/9 (67%), and isolated hepatic perfusion in 2/9 (22%). Of the eight patients who received systemic chemotherapy/biotherapy, 5 also had surgical debulking. The agents utilized for systemic chemotherapy varied (Table 2). Most patients receiving systemic chemotherapy (6/8, 75%) received a tyrosine kinase inhibitor (sorafenib, sunitinib, and/or imatinib) per an approved protocol. Other biotherapy treatments included IL-2 (2/8 patients), IL-2 plus PD-1 monoclonal antibody vaccine (1/8), GM-CSF with isolated hepatic perfusion (1/8), and TGF- β (1/8).

Most patients had a favorable initial response. Initial response to therapy was reported as regression (or no recurrence for initial surgical resections) in 5/9 patients

(56%), stable disease in 3 patients (33%), and disease progression in one patient (11%).

The median survival time from the diagnosis of metastasis was 51 months (range 27-123 months, SD +/-31.8 months). At the time of manuscript submission, four patients are still living.

DISCUSSION

Metastatic UM is a systemic disease that carries with it a very poor prognosis. Herein we report an institutional series of long survivors (>2 years) with metastatic uveal melanoma with an average 51 month survival.

A significant limitation of our study is the small number of patients meeting the survival criteria. This small sample size is related to the poor prognosis of this relatively rare disease. Another limitation is the use of various modalities in the treatment of these patients.

We investigated the primary tumor characteristics in long-survivors with metastatic uveal melanoma. Numerous primary tumor risk factors have been identified that predispose to a poor outcome. Some of these include largest

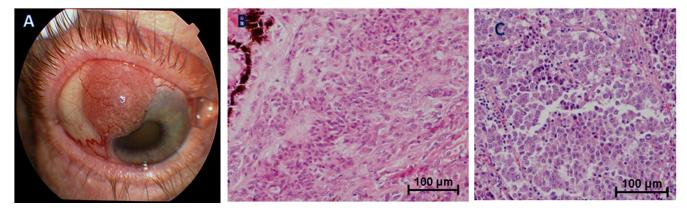

Fig. (1). (A) External photograph depicting extrascleral extension of amelanotic iris/ciliary body melanoma; (B) Histologic features of primary tumor showing a mixed cell morphology with anaplastic epithelioid and spindle malignant melanoma cells invading the ciliary body. Choroidal and iris involvement were also present (not shown); (C) Histologic features of metastatic liver lesion showing malignant melanoma cells of epithelioid type with inflammatory infiltrate.

tumor dimension [9], epithelioid cell type [9], ciliary body involvement [9], postlaminar optic nerve invasion [10], extraocular tumor extension [11], older age [12], and male sex [12]. Despite the long survival in our group, the primary tumors had a range of stages and markers for metastatic disease. Of the six patients that an AJCC primary tumor stage could be determined, three patients had stage 1, two had stage 3, and one had stage 4 disease. There were also two patients with extrascleral extension of the tumor (Fig. 1) and three with optic nerve infiltration. Despite these poor prognostic indicators in the primary tumor, long-term survival was still achieved.

Interestingly, the majority of the primary tumors (7/8) of long survivors originated in the choroid and did not involve the ciliary body. The one tumor in the series that involved the ciliary body may have originated in the iris, but ciliary body origin could not be excluded. Typically UM of ciliary body origin carries significant risk of systemic spread [13]. These tumors tend to have cytogenetic abnormalities that predispose to metastatic disease [14]. Somatic chromosomal abnormalities including monosomy of chromosome 3 and chromosome 8 gains have been found to be predictive of metastatic development [14]. Gene expression profiling has also been a powerful tool allowing clinicians to stratify uveal melanoma patients into two risk groups - high (class 2 tumors) and low risk (class 1 tumors) for metastatic spread [15]. Importantly, monosomy of chromosome 3 in metastatic UM has now been associated with a poor response to metastatic treatment, whereas disomy and partial change of chromosome 3 is associated with a better response [16]. It is plausible that tumors of more posterior choroidal origin may have cytogenetic differences associated with slower growth and longer survival with metastasis.

While initial metastasis to the liver may portend a poorer prognosis than to the lung or soft tissue [8,17], recent research has focused on the number of liver metastases as not only a prognostic factor but a way to guide treatment. Of the 6 patients in this study with initial spread to the liver, 5 had 3 or fewer metastases detected on initial presentation. Numerous studies have showed that increased bulk of liver disease is correlated with survival. *Frenkel et al.* found that patients with <6 metastatic hepatic lesions have a statistically significant survival benefit over those with 6 or greater

hepatic lesions [18]. Aoyama et al. also found prolonged

survival in selected patients who underwent metastatectomy of liver lesions for uveal melanoma [19]. Currently, no randomized controlled trial has completely defined the role of surgical resection in patients with metastatic uveal melanoma.

Screening labs, LDH and LFTs were evaluated in our patients. The initial LDH blood work was elevated in 2/6 of patients at the time of detection of metastatic disease and LFTs (AST, ALT, and AP) were within normal limits in all patients with available data. These data support the findings of others that current bloodwork screening tools are not sufficiently sensitive for early detection of metastatic disease [20].

The primary non-surgical means of treatment in this series was systemic chemotherapy (78%) and included a variety of different agents (Table 2). Despite the seeming benefit of this aggressive treatment, a large meta-analysis of literature through 2007 has shown little benefit from therapy [21]. Notably, this study did not evaluate data from some recent therapies which appear more promising such as sunitinib [22].

Despite the poor prognosis of this disease, numerous factors have been associated with prolonged survival of patients with metastatic uveal melanoma. Rietschel et al. found that prolonged survival correlated with lung/soft tissue as first site of metastasis, treatment with surgery or intrahepatic therapy, female sex, age younger than 60, and a longer interval from diagnosis to development of metastatic spread [8]. Our patient group had a number of characteristics predisposing to prolonged survival that agreed with previous studies including younger patient age (mean 44.1 years), treatment with surgery or intrahepatic chemotherapy (100%), and longer disease free interval from melanoma primary tumor diagnosis to metastasis (mean 125.9 months, median 94 months). For comparison, the series by Rietschel et al. had a median 53 month disease free interval in their unselected series with a high proportion of long survivors [8].

In conclusion, further study of larger numbers of longsurvivors and short-survivors with uveal melanoma is needed to identify biologic differences that could be utilized to promote longer survival and better management for patients with metastatic uveal melanoma.

ACKNOWLEDGEMENT

Funding: The Patti Blow Research Fund and OSU Department of Ophthalmology and Visual Sciences Research Fund.

CONFLICT OF INTEREST

Declared none.

REFERENCES

- Scotto J, Fraumeni JF Jr, Lee JA. Melanomas of the eye and other noncutaneous sites: epidemiologic aspects. J Natl Cancer Inst 1976; 56: 489-91.
- [2] The Collaborative Ocular Melanoma Study (COMS) randomized trial of pre-enucleation radiation of large choroidal melanoma II: initial mortality findings. COMS report no. 10. Am J Ophthalmol 1998; 125: 779-96.
- [3] Diener-West M, Earle JD, Fine SL, *et al.* The COMS randomized trial of iodine 125 brachytherapy for choroidal melanoma, III: initial mortality findings. COMS Report No. 18. Arch Ophthalmol 2001; 119: 969-82.
- [4] Hawkins BS. The Collaborative Ocular Melanoma Study (COMS) randomized trial of pre-enucleation radiation of large choroidal melanoma: IV. Ten-year mortality findings and prognostic factors. COMS report number 24. Am J Ophthalmol 2004; 138: 936-51.
- [5] Diener-West M, Reynolds SM, Agugliaro DJ, et al. Development of metastatic disease after enrollment in the COMS trials for treatment of choroidal melanoma: Collaborative Ocular Melanoma Study Group Report No. 26. Arch Ophthalmol 2005; 123: 1639-43.
- [6] Collaborative Ocular Melanoma Study Group. Assessment of metastatic disease status at death in 435 patients with large choroidal melanoma in the Collaborative Ocular Melanoma Study (COMS): COMS report no. 15. Arch Ophthalmol 2001; 119: 670-6.
- [7] Gragoudas ES, Egan KM, Seddon JM, et al. Survival of patients with metastases from uveal melanoma. Ophthalmology 1991; 98: 383-9; discussion 390.
- [8] Rietschel P, Panageas KS, Hanlon C, Patel A, Abramson DH. Chapman PB. Variates of survival in metastatic uveal melanoma. J Clin Oncol 2005; 23: 8076-80.

Received: May 30, 2012

Revised: June 11, 2012

Accepted: June 11, 2012

© Buzzacco et al.; Licensee Bentham Open.

This is an open access article licensed under the terms of the Creative Commons Attribution Non-Commercial License (http://creativecommons.org/licenses/by-nc/3.0/) which permits unrestricted, non-commercial use, distribution and reproduction in any medium, provided the work is properly cited.

- [9] Seddon JM, Albert DM, Lavin PT, Robinson N. A prognostic factor study of disease-free interval and survival following enucleation for uveal melanoma. Arch Ophthalmol 1983; 101: 1894-9.
- [10] Weinhaus RS, Seddon JM, Albert DM, Gragoudas ES, Robinson N. Prognostic factor study of survival after enucleation for juxtapapillary melanomas. Arch Ophthalmol 1985; 103: 1673-7.
- [11] Coupland SE, Campbell I, Damato B. Routes of extraocular extension of uveal melanoma: risk factors and influence on survival probability. Ophthalmology 2008; 115: 1778-85.
- [12] Isager P, Ehlers N, Overgaard J. Prognostic factors for survival after enucleation for choroidal and ciliary body melanomas. Acta Ophthalmol Scand 2004; 82: 517-25.
- [13] Singh AD, Shields CL, Shields JA. Prognostic factors in uveal melanoma. Melanoma Res 2001; 11(3): 255-63.
- [14] Damato B, Duke C, Coupland SE, et al. Cytogenetics of uveal melanoma: a 7-year clinical experience. Ophthalmology 2007; 114: 1925-31.
- [15] Onken MD, Worley LA, Ehlers JP, Harbour JW. Gene expression profiling in uveal melanoma reveals two molecular classes and predicts metastatic death. Cancer Res 2004; 64: 7205-9.
- [16] Verma V, Abdel-Rahman M, Christopher B, Cebulla C, Davidorf F. Monosomy 3 status of metastatic uveal melanomas is associated with rapidly aggressive, therapy-resistant tumors. Invest Ophthalmol Vis Sci 2011; 52: ARVO E-Abstract 5383.
- [17] Rajpal S, Moore R, Karakousis CP. Survival in metastatic ocular melanoma. Cancer 1983; 52: 334-6.
- [18] Frenkel S, Nir I, Hendler K, et al. Long-term survival of uveal melanoma patients after surgery for liver metastases. Br J Ophthalmol 2009; 93: 1042-6.
- [19] Aoyama T, Mastrangelo MJ, Berd D, et al. Protracted survival after resection of metastatic uveal melanoma. Cancer 2000; 89: 1561-8.
- [20] Augsburger JJ, Correa ZM, Trichopoulos N. Surveillance testing for metastasis from primary uveal melanoma and effect on patient survival. Am J Ophthalmol 2011; 152: 5-9.e1.
- [21] Augsburger JJ, Correa ZM, Shaikh AH. Quality of evidence about effectiveness of treatments for metastatic uveal melanoma. Trans Am Ophthalmol Soc 2008; 106: 128-35; discussion 135-127.
- [22] Tijani LA, Luadadio M, Mastrangelo MJ, Sato T. Final results of a pilot study using sunitinib malate in patients with stage IV uveal melanoma. ASCO Annual Meeting; 2010 June 4-8; Chicago, Illinois. Abstracts 8577, 2010; p. 28.