

In Vivo Confocal Microscopic Evaluation of Corneal Langerhans Cells in Dry Eye Patients[§]

Federica Machetta¹, Antonio M. Fea¹, Alessandro G. Actis^{*1}, Ugo de Sanctis¹, Paola Dalmaso² and Federico M. Grignolo¹

¹Department of Surgical Sciences, University of Torino, Italy

²Department of Public Health and Microbiology, Turin University, Italy

Abstract: *Purpose.* To assess inflammatory involvement of cornea in dry eye by means of confocal microscopy, evaluating the presence and distribution of Langerhans cells (LCs).

Methods: 98 eyes of 49 subjects were enrolled: 18 subjects affected by Sjögren Syndrome Dry Eye (SSDE), 17 with Non-Sjögren Syndrome Dry Eye (NSSDE), 14 healthy volunteers. Dry eye symptoms, tear film, ocular surface damage and corneal confocal microscopy were analyzed.

Results: A significant increase of LCs density was observed at sub-basal nerve plexus (SSDE = 79 cells/mm² and NDE = 22 cells/mm²; $p = 0,0031$) and sub-epithelial nerve plexus (SSDE = 38 cells/mm² and NDE = 3 cells/mm²; $p = 0,0169$) in central cornea of SSDE group. An increased number of LCs from the center to the periphery of the cornea was observed, significant only in healthy volunteers group. In dry eye patients there was an increase in LCs density in both peripheral and central cornea with a significant difference between NDE (14,66 cells/mm²) and SSDE (56,66 cells/mm²) only in central cornea ($p = 0,0028$). In SSDE group, mean density of LCs in central cornea results also superior to NSSDE group (29,33 cells/mm²).

There was no correlation between LCs density and dry eye symptoms, tear film deficiency and ocular surface damage.

Conclusion: This study demonstrates the activation of an inflammatory and immunological reaction in cornea of NSSDE and SSDE patients. Confocal microscopy can be an important diagnostic tool in evaluation and follow-up of dry eye disease.

Keywords: Confocal microscopy, cornea, dry eye, Langerhans cells, Sjögren.

INTRODUCTION

Tear film deficiencies are among the most common eye problems [1]: epidemiologic studies have reported that more than 6% of the population over the age of 40 suffer from dry eye, with the prevalence increasing to 15% of the population over the age of 65 [2-4]. Using a prevalence of 6% and the 2000 census data, there are an estimated 7.1 million people in the US over the age of 40 who experience dry eye symptoms. Most studies have found an increasing prevalence with age and some studies have shown a greater prevalence of dry eye among women [2, 4, 5].

The 2007 International *Dry Eye Workshop* (DEWS) [6] defined dry eye as a multifactorial disorder of the tear film and ocular surface that results in eye discomfort, visual disturbance, and often ocular surface damage, characterized

by hyperosmolarity of tear film and inflammation of ocular surface.

Rheumatologic diseases are often associated with ophthalmic findings, particularly ocular surface diseases and dry eye diseases. Sjögren syndrome (SS) is a multisystem autoimmune disease characterized by hypofunction of the salivary and lacrimal glands. It is among the group of diseases overseen by rheumatologists and its management requires 3 areas of specialty practice: rheumatology, ophthalmology and oral medicine. It is clear that SS is a systemic, multiorgan autoimmune disease, that it has got a chronic or progressive course and that is characterized by secretory dysfunction [7, 8]. The American College of Rheumatology [8] recently proposed a classification which applies to individuals with sign/symptoms that may be suggestive of SS. Particularly it is fundamental to have at least 2 of the following 3 objective features:

1. Positive serum anti-SSA/Ro and/or anti-SSB/La or (positive rheumatoid factor and ANA titer $\geq 1:320$)
2. Labial salivary gland biopsy exhibiting focal lymphocytic sialadenitis with a focus score ≥ 1 focus/4 mm²

*Address correspondence to this author at the Clinica Oculistica Universitaria, Via Juvarra 19, 1021, Torino, Italy; Tel: +39 011 5666032; Fax: +39 011 539024; E-mail: alessandro.actis@gmail.com

[§]This study has been performed with informed consent and following all the guidelines for experimental investigations required in our Department. It was performed in accordance with the ethical standards laid down in the 1964 Declaration of Helsinki and its later amendments.

3. Dry eye disease with keratoconjunctivitis sicca with ocular staining score > 3 (in individuals not using hypotensive eye drops for lowering intraocular pressure and in individuals that did not underwent corneal surgery or cosmetic eyelid surgery in the last 5 years).

In the clinical evaluation of dry eye patients there is no actually established gold standard: several test are used in the clinical practice which analyze patient's symptoms, tear production, tear quality, ocular surface damage. All of these diagnostic test have low sensibility and little reproducibility, in particularly in patients with severe dry eye [9].

Tear film hyperosmolarity is recognized as an important pathogenetic factor in dry eye syndrome, but its use is currently limited due to the complexity in its measurement.

Purpose of this work is to evaluate the presence and distribution of Langherans cells (LCs) in cornea of dry eye patients by means of confocal microscopy, in order to demonstrate an inflammatory reaction.

Originally described by Engelmann in 1867 [10], dendritic cells (DCs) are antigen-presenting cells (APCs) of bone marrow origin: the current concept is that corneal epithelial DCs are identical to the immunologically active LCs of the epidermis. The distribution of LCs in the central cornea is an issue of ongoing discussion: some investigators have already shown the presence of LCs in patients with herpes keratitis [11], in contact lens wearers and in healthy volunteers [12, 13] by using confocal microscopy.

In dry eye disease, *in vivo* confocal microscopy has provided new information on the whole-ocular surface morphofunctional unit. It has also improved understanding of pathophysiologic mechanisms and helped in the assessment of prognosis and treatment [14].

Furthermore, confocal microscopy allows quick, noninvasive, steady-state respectful examination of the ocular surface at cellular level to be performed and has potential to be used in the future as a biomarker and to contribute to optimize the tailored management of these diseases [15].

MATERIALS AND METHODS

This study was performed with the ethical standards laid down in the 1964 Declaration of Helsinki and its later amendments.

We consecutively enrolled 3 groups of subjects: 18 patients affected by Sjögren Syndrome (SSDE, Sjögren Syndrome Dry Eye), 17 patients affected by Non Sjögren Syndrome Dry Eye (NSSDE) and 14 healthy volunteers (NDE, Non Dry Eye).

Inclusion criteria in the SSDE group were:

- the diagnosis of Sjögren Syndrome according to the diagnostic criteria of SICCA consensus [8].

Inclusion criteria in the NSSDE group were:

- dry eye diagnosed by Schirmer's test without anesthesia < 10 mm/5 minutes, symptoms and signs of dry eye, not recognized as Sjögren Syndrome.

Inclusion criteria in the normal control subjects group were:

- Schirmer 's test without anesthesia > 10 mm/5 minutes
- FBUT (Fluorescein Break Up Time) > 10 seconds
- absence of fluorescein and lissamine green staining.

Exclusion criteria in all groups included:

- use of contact lenses
- previous ocular trauma or surgery
- drug allergies
- systemic or ocular diseases except dry eye itself and evolving cataract
- patients less than 18 years old
- pregnant or nursing women
- inability to understand and/or complete the OSDI questionnaire and the tests

Each subject, following detailed explanation and acquisition of informed verbal consent, was evaluated by this procedure:

1. Ocular Surface Disease Index (OSDI) questionnaire
2. slit lamp examination of lid and ocular surface
3. tear meniscus height (TMH) assessment
4. FBUT measurement
5. Schirmer's test without anesthesia
6. Oxford Grading Scheme (OGS) evaluation of ocular surface fluorescein and Lissamine green staining
7. corneal confocal microscopy with *Heidelberg Retina Tomograph* in combination with *Rostock Cornea Module*: a detachable system equipped with a water contact objective (63x/0.9 W, 670 nm, ∞/0; Zeiss, Jena, Germany). The device includes a contact system under a video control. The focus level was defined and changed in axial direction by both external manual and internal z-scan, generating images of the cornea with precise information on the depth of the analysis. The confocal microscopy was performed, after topical application of anesthesia (oxybuprocaine hydrochloride 0.4%) and a drop of carbomer gel (COMFORT[®] gel, Bausch & Lomb, Berlin, Germany) in the eye with the lowest Schirmer test for dry eye patients and in the eye with the higher Schirmer test in normal subjects, in two different corneal areas: central and peripheral at six o'clock. A total number of three sections (intermediate epithelial cells, sub-basal nervous plexus and sub-epithelial nervous plexus) in each studied area was examined: the number of LCs was counted manually in the largest ROI (maximum *Region Of Interest*: 0.1589 mm²) per epithelial section by using a grid system with a 50-μm grid width and is given as cells per square millimetre.
8. Intermediate epithelial cells section was defined [16] as the epithelial layer between the surface epithelium

cells (that have got light cells boundaries and bright visible nuclei) and basal epithelium cells (smaller cells with light cells boundaries and without visible nuclei). The sub-basal layer [17] was defined as the layer included between the basal epithelial layer (clearly demarcated with reflective cell borders to dark non-reflective cell bodies) and the Bowman layer (that appears as a transitional zone bordered by the basal epithelium and the anterior stroma, distinguished by branching nerve fibres against an amorphous background).

9. The sub-epithelial layer was defined as the anterior 2/3 of the corneal stroma where the large nerve fibers enters [16].

Statistical Analysis

In 98 eyes of 49 subjects enrolled in the study only one eye in each patient was studied by confocal microscopy and used for statistical analysis:

- NDE group: the eye with the highest score at the Schirmer test
- SSDE and NSSDE groups: the eye with the lowest score at the Schirmer test

Differences between qualitative variables were tested using the chi-square test (Pearson) or the Fischer test. Differences between quantitative variables were studied using the variance analysis: for normally allocated data with t-test corrected according to Bonferroni for meaningful differences, for non-normally distributed data with the Kruskal-Wallis test or the Wilcoxon rank-sum (Mann-Whitney) if the variance analysis was significant.

Correlation coefficients (between the number of LCs and OSDI, BUT, TMH, Schirmer test, OSG) were calculated with the Spearman test.

RESULTS

All subjects examined in the study were women and there were not significant differences ($p = 0.06$) between their mean age.

Symptoms complained by subjects and evaluated by OSDI questionnaire were significantly or marginally significantly different between groups (SSDE *versus* NDE: $p = 0.001$; SSDE *versus* NSSDE: $p = 0.052$; NSSDE *versus* NDE: $p = 0.054$). Higher OSDI scores in the NSSDE and NDE group can be due to the excessive scatter of the index [18].

Examination of ocular surface showed a significant incidence of blepharitis ($p = 0.008$) in eyes affected by dry eye compared to normal eyes (72.2% SSDE and 70.5% NSSDE), absence of lid keratinisation in normal subjects, significant prevalence of lacrimal meniscus irregularity (5.8% NSSDE and 5.6% SSDE; $p = 0.005$) and conjunctival redness in dry eyes (58.8% NSSDE and 77.7% SSDE; $p = 0.005$).

Tears film evaluation showed significant reduction in TMH, BUT and Schirmer test values in dry eyes.

Ocular surface staining with fluorescein and Lissamine green showed a significant prevalence of epithelial damage,

graded as the Oxford Grading Scheme (OGS), in subjects affected by dry eye ($p = 0.001$) (Table 1).

The number of LCs was counted manually in each corneal section: Table 2 gives the frequency of LCs in central and peripheral corneal sectors and the density of LCs in each corneal section. A significant increase of LCs density was observed at sub-basal nervous plexus (SSDE = 79 cells/mm² and NDE = 22 cells/mm²; $p = 0.0031$ - Wilcoxon rank-sum) and sub-epithelial nervous plexus (SSDE = 38 cells/mm² and NDE = 3 cells/mm²; $p = 0.0169$ - Wilcoxon rank-sum) in central cornea of patients affected by Sjögren Syndrome.

Table 2 gives also the mean values of LCs density calculated in central corneas and peripheral corneas of each group. There was a difference in LCs distribution: an increasing cell number from the center to the periphery of the cornea, but this trend difference between LCs density in these two corneal areas was significant only in normal subjects (NSSDE: $p = 0.0605$; SSDE: $p = 0.4859$; NDE: $p = 0.0019$ - Wilcoxon test).

There was not a significant difference between the gradient of LCs distribution (calculated from the difference of LCs density in central and peripheral corneas) in each group ($p = 0.5093$, Kruskal-Wallis test).

Essentially there was an increase in LCs corneal density in both the central and peripheral areas of dry eye patients, with a statistically significant difference between normal subjects (NDE = 14.66 cells/mm²) and dry eye patients with Sjögren Syndrome (SSDE = 56.66 cells/mm²) only in central sectors of the cornea ($p = 0.0028$ - Wilcoxon rank-sum). In SSDE group the mean value of density in central cornea resulted superior to NSSDE group (NSSDE = 29.33 cells/mm²).

No correlation was found ($p > 0.05$ - t test) between LCs density and dry eye symptoms (evaluated with OSDI), tear film deficiency and ocular surface damage (evaluated with FBUT, TMH, Schirmer's test, staining with fluorescein and lissamine green). The correlation between OSDI and LCs density is displayed in Figs. (1, 2).

DISCUSSION

We decided to analyze the intermediate corneal epithelial layers, particularly at the level of basal epithelial cells and sub-basal nerve plexus. It is well described [12] that LCs are located at depth of 35-60 μm , preferentially within the level of basal epithelial cells and sub-basal nerve plexus. This preferential localization of the LCs in the direct vicinity of nerve fibers or at least at the level of nerve bundles might be attributed to and explained by their usage of nerve plexus for intraepithelial movement [12].

We could observe LCs corneal cells (with different frequency and density in the different examined corneal areas) in 47 patients out of 49 subjects (95%). In 2 patients affected by NSSDE we couldn't find LCs. This percentage is much higher if compared to Zhivov *et al.* [12, 13] results in normal subjects (31.3%) and in contact lens wearers (59%). This could be partially explained by considering that Zhivov *et al.* [13] evaluated a different sample of patients: younger and more heterogeneous in sex distribution than our.

Table 1. Population characteristics and clinical data.

Population Characteristics and Clinical Data	SSDE (n = 18)	NSSDE (n = 17)	NDE (n = 14)	P Value
Age				
Average age (years)	57.33	59.82	51.43	0.06
Range (years)	34-69	38-76	39-77	
OSDI Results				
Average score	53.84±20.49	36.71±23.55	18.56±15.99	SSDE vs NDE 0.0001 SSDE vs NSSDE 0.052 NSSDE vs NDE 0.054
Range	20.83-77.77	2.08-81.25	0-27.73	
Slit Lamp Examination (Number of Patients and %)				
Eyelid malpositions	0 (0%)	0 (0%)	0	SSDE and NSSDE vs NDE >0.05
Blepharitis	13 (72.22%)	12 (70.59%)	3 (21.43%)	SSDE and NSSDE vs NDE 0.008
Lid keratinisation	4 (22.22%)	3 (17.65%)	0	SSDE and NSSDE vs NDE 0.196
Lacrimal meniscus irregularity	1 (5.56%)	1 (5.88%)	10 (71.43%)	SSDE and NSSDE vs NDE 0.005
Conjunctival redness	14 (77.78%)	10 (58.82%)	0	SSDE and NSSDE vs NDE 0.005
Follicles ± papillae (conjunctival)	3 (16.67%)	2 (11.76%)	0	SSDE and NSSDE vs NDE 0.356
Tear Film Evaluation				
TMH (in mm) average	0.13	0.19	0.28	SSDE and NSSDE vs NDE 0.0001
TMH (in mm) standard deviation	0.07	0.07	0.05	
BUT (in seconds) median	3	4	11.5	SSDE and NSSDE vs NDE 0.0001
BUT (in seconds) range	2-8	2-8	10-25	
Schirmer test (in mm) median	2.5	6	12.5	SSDE and NSSDE vs NDE 0.0001
Schirmer test (in mm) range	0-10	2-10	10-32	
Ocular Surface Staining Evaluation				
FOGS Average	2.22	1.47	0	SSDE and NSSDE vs NDE 0.0001
FOGS Standard Deviation	1.16	1.00	0	
LGOGS Average	2.5	1.76	0	SSDE and NSSDE vs NDE 0.0001
LGOGS Standard Deviation	1.09	1.09	0	

SSDE: Sjögren Syndrome Dry Eye, NSSDE: Non Sjögren Syndrome Dry Eye, NDE: Non Dry Eye; OSDI: Ocular Surface Disease Index; THM: Tear meniscus height; BUT: break up time; FOGS: Fluorescein Oxford Grading Scheme; LGOGS: Lissamine Green Oxford Grading Scheme.

Comparing our data to Zhivov *et al.* [12, 13] it seem that population examined in the present study has got an higher frequency of cornea LCs, but a lower density of these cells. These Authors calculated an average density of LCs of 34 ± 3 cells/mm² in central cornea and 98 ± 8 cells/mm² in peripheral cornea for the normal healthy volunteers and an average density of 78 ± 25 cells/mm² in central cornea and 210 ± 24 cells/mm² in peripheral corneal of contact lens wearers. This difference can be explained by the fact that in our study we calculated the average values of LCs density observed in intermediate epithelial sectors, in sub-basal nerve plexus and in the sub-epithelial one (including areas where we didn't observe LCs). In fact, if we consider the density of LCs in

the sub-basal nerve plexus only, data of our study are more similar to Zhivov *et al.* [11]: NDE: 22 cell/mm² versus 82 cell/mm²; NSSDE: 44 cell/mm² versus 88 cell/mm²; SSDE: 79 cell/mm² versus 119.5 cell/mm².

LCs were observed especially in the sub-basal nerve plexus in all groups (Table 2). Furthermore the density values of LCs seems to decrease from peripheral corneal to central corneal (Table 2). This gradient difference seems to reduce (even if without statistical significant $p = 0.5$) in NSSDE patients and particularly in SSDE patients, where the gradient is minimal (NDE: 14.66 cell/mm² versus 44 cell/mm²; NSSDE: 29.33 cell/mm² versus 58.66 cell/mm²; SSDE: 56.66 cell/mm² versus 58.83 cell/mm²) (Fig. 3).

Table 2. Presence and distribution of Langerhans Cells in different corneal sections and areas.

Presence of LCs (% of Positivity of LCs)		SSDE	NSSDE	NDE	P Value	
Central cornea	1	55.55	29.41	35.71	SSDE and NSSDE vs NDE 0.0833	
	2	100	88.23	92.85		
	3	77.77	41.17	50		
Peripheral cornea	1	66.66	35.29	57.14		SSDE and NSSDE vs NDE 0.0098 SSDE vs NDE 0.0031
	2	100	88.23	100		
	3	83.33	47.05	64.28		
LCs Density in Each Corneal Section (Cell/mm²)						
Central cornea	1 (median)	25	0	0	SSDE and NSSDE vs NDE 0.0833	
	1 (range)	0-126	0-50	0-31		
	2 (median)	79	44	22	SSDE and NSSDE vs NDE 0.0098 SSDE vs NDE 0.0031	
	2 (range)	13-371	0-392	0-63		
	3 (median)	38	0	3	SSDE and NSSDE vs NDE 0.0130 SSDE vs NDE 0.0169	
	3 (range)	0-201	0-76	0-44		
Peripheral cornea	1 (median)	34,5	0	16	SSDE and NSSDE vs NDE 0.2343	
	1 (range)	0-107	0-164	0-44		
	2 (median)	119.5	88	82	SSDE and NSSDE vs NDE 0.0791	
	2 (range)	25-398	0-541	6-258		
	3 (median)	50	0	22	SSDE and NSSDE vs NDE 0.0791	
	3 (range)	0-189	0-157	0-101		
Mean LCs Density in Each Corneal Area (Cell/mm²)						
Central cornea (median)		56.66	29.33	14.66	SSDE and NSSDE vs NDE 0.0061	
Central cornea (range)		4.33-165.33	0-130.66	0-42		
Peripheral cornea (median)		58.83	58.66	44	SSDE and NSSDE vs NDE 0.1032	
Peripheral cornea (range)		21-159.33	0-220	2-119.33		
		<i>P</i> between central and peripheral 0.4859 (Wilcoxon test)	<i>P</i> between central and peripheral 0.0605 (Wilcoxon test)	<i>P</i> between central and peripheral 0.0019 (Wilcoxon test)		

1. Intermediate epithelial cell layers

2. Sub-basal nerve plexus

3. Sub-epithelial nerve plexus

LCs: Langerhans Cells; SSDE:Sjögren Syndrome Dry Eye; NSSDE: Non Sjögren Syndrome Dry Eye; NDE: Non Dry Eye.

Considering the analysis in the different corneal sections, density of LCs is superior in the SSDE group if compared to NDE group at the sub-basal nerve plexus (SSDE: 79 cell/mm² versus NDE: 22 cell/mm²; *p* = 0.0031) and at sub-epithelial plexus (SSDE: 38 cell/mm² versus NDE: 3 cell/mm²; *p* = 0.0169). Difference between SSDE group and NSSDE group is significant only at sub-epithelial plexus (SSDE: 38 cell/mm² versus NSSDE: 0 cell/mm²; *p* = 0.0109).

Comparing now the mean density values of LCs (average value calculated from the LCs density at the three different corneal sections) we can underline a significant difference between the NDE group and the SSDE group (SSDE: 56.66 cell/mm² versus NDE: 14.66 cell/mm²; *p* = 0.0028) and between the SSDE group and the NSSDE group (SSDE: 56.66 cell/mm² versus NSSDE: 29.33 cell/mm²; *p* = 0.0332) in the central cornea. We didn't observe significant differences in the peripheral cornea. This is in agreement with previous studies [12, 13, 19] which demonstrated that in

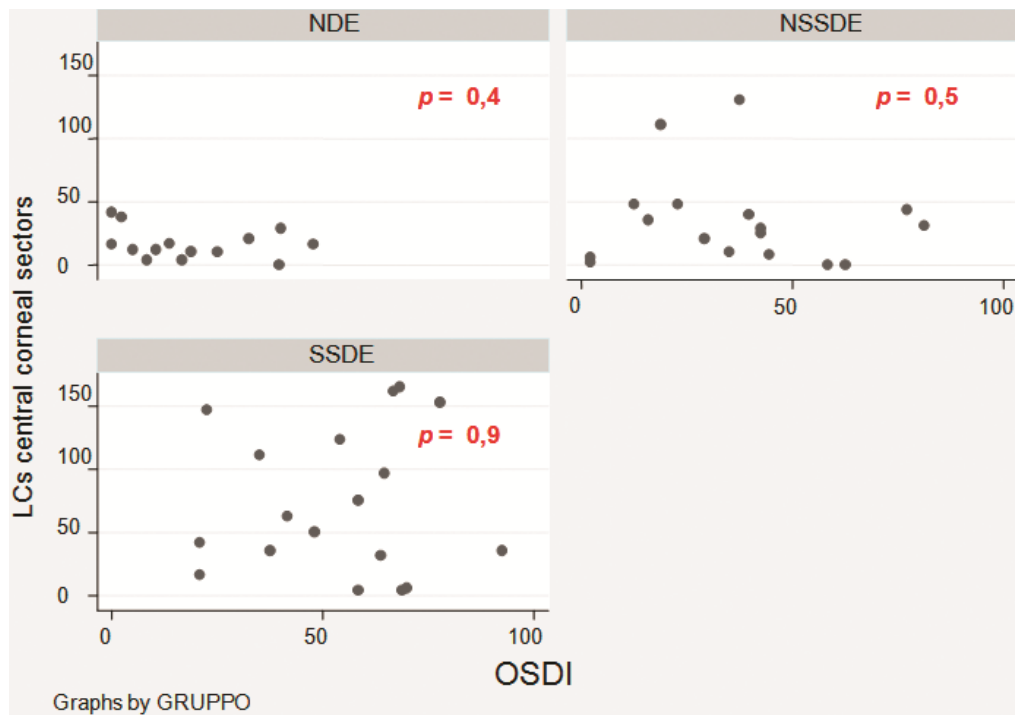

Fig. (1). Correlation between LCs density in central cornea and OSDI.

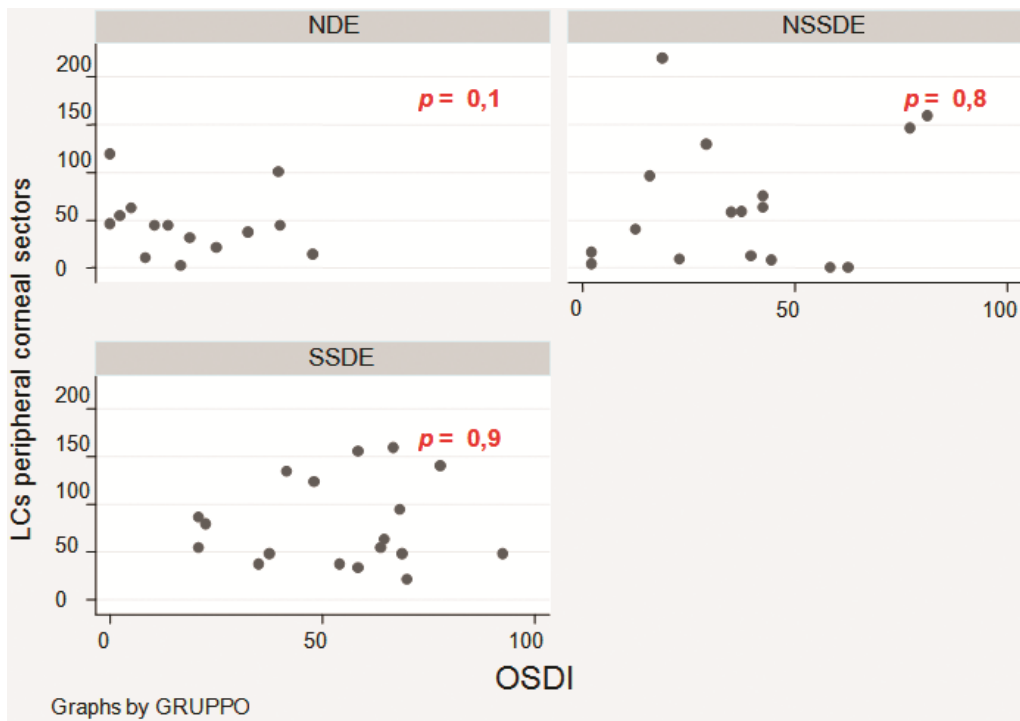

Fig. (2). Correlation between LCs density in peripheral cornea and OSDI.

the corneal limbal epithelium, dendritic cells are present in almost every healthy subject, while in the central cornea only 20-30% of healthy controls show APCs.

Therefore, we found an increase in the Langherans cells number in the central corneal of dry eye patients. This increment is significant only in patients affected by Sjögren syndrome, that usually leads to a more severe keratoconjunctivitis sicca. We didn't observe a significant difference

in LCs density values in the peripheral cornea of dry eye patients and normal patients.

Lin H *et al.* [20] recently investigated the morphology, distribution and density of inflammatory cells in the corneal epithelium of NSSDE, SSDE and healthy volunteers subjects, finding a significant correlation between LCs and leukocytes density and the severity of the clinical evaluation. The increased density of epithelial DCs observed by Lin may

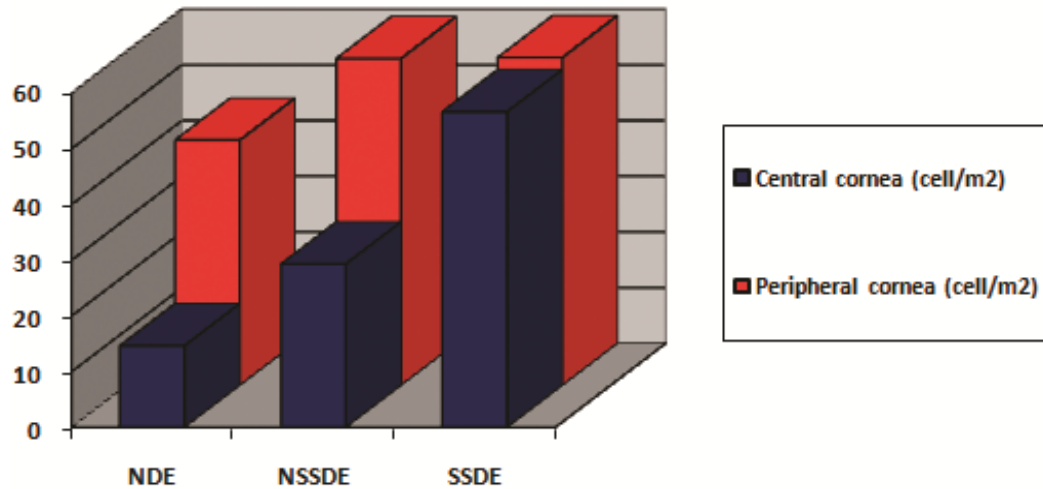

Fig. (3). LCs gradient difference between central and peripheral cornea in NDE, NSSDE e SSDE patients.

indicate - as our results - a heightened immune status of the cornea.

Marsovszky L. *et al.* [21] found a prevalence of central and peripheral LCs - together with central LCs morphology values - significantly higher than normal in patients affected by rheumatoid arthritis. This alteration of LCs in rheumatoid arthritis suggests an active inflammatory process in the cornea, which may reflect an increased activation state of the innate immune system, even in inactive stages of the disease and without ocular symptoms.

A recent research studied ocular surface inflammation in relation to systemic disease activity in rheumatoid arthritis (RA) patients with or without secondary Sjögren's syndrome (SSII and non-SSII respectively). Differences in the clinical, cellular and cytokine responsiveness to systemic RA treatments show that the ocular surface pathology is dissimilar for RA SSII and RA non-SSII patients [22].

Little is known about the exact molecular mechanisms that regulating LC maturation in the cornea, or those keeping large numbers of these LCs in an immature state. Centripetal migration of LCs play a critical role in promoting immunoinflammatory responses in the eye, but the molecular mechanisms responsible for ocular LC migration are poorly understood [23], also because corneal tissue is avascular and without lymphatic support.

In the murine corneal epithelium after cauterization of the central cornea, a migration and maturation of resident LCs and expression of MHC II has been demonstrated, without expression of these molecule in peripheral cornea. Hamrah *et al.* [24] found that in inflammation, the expression of MHC class II and B7 molecules (CD80 and CD86) is potently upregulated. This upregulation was observed in cauterized corneas uniformly at day 3 after cauterization: first near the cautery sites and later throughout the cornea. Although cells migrating into the cornea from the limbus also contribute to the increased density of MHC class II⁺ and B7⁺ cells, data of this study suggest that most of these cells, especially in the central and paracentral areas, are resident LCs.

The concept of centripetal LCs migration is well described in literature. Some Authors [25] hypothesized the

“X,Y,Z theory”, considering “X” the proliferation of basal epithelial cells; “Y” the contribution to the cell mass by centripetal movement of peripheral cells; and “Z” the epithelial cell loss from the surface. The maintenance of corneal epithelium can be defined by the equation: “X + Y = Z”, which states that if the corneal epithelium is to be maintained, cell loss must be balanced by cell replacement.

Banchereau and Steinman [26] underlined that B and T lymphocytes are the mediators of immunity, but their function is under the control of dendritic cells. Dendritic cells in the periphery capture and process antigens, express lymphocyte co-stimulatory molecules, migrate to lymphoid organs and secrete cytokines to initiate immune responses. They not only activate lymphocytes, they also tolerize T cells to antigens that are innate to the body (self-antigens), thereby minimizing autoimmune reactions. We don't know exactly what determines the direction and the movement of DCs. It is well known that cytokines and chemochines (i.e. GM-CSF, TNF- α and IL-1, MIP-1 α and - β) can modulate movements [27, 28] and maturation of DCs. Among these IL-1 e TNF- α are more expressed in tear fluid and conjunctival cytology of dry eye patients [29].

Using *in vivo* confocal microscopy LCs appears as bright corpuscular particles with different morphologies: individual cell bodies without processes, cells bearing dendrites or cells arranged in a network *via* long interdigitating dendrites. In Fig. (4) we can observe LCs with confocal microscopy in a SSDE patient (Fig. 4).

Langherans' cells with dendritis are more frequently described in the peripheral cornea, while Langherans' cells without dendritis are described both in central and peripheral cornea, more frequently in central sectors. The central cornea is endowed with these cells that seems to be the immature and precursor DCs, both in the epithelium and the stroma, where in Langerhans cells and monocytic DC reside, respectively [16, 20, 30].

In the present study we couldn't observe a significant difference between the morphology of LCs in the central or in the peripheral corneal sectors. We could not appreciate any difference between the morphology of LCs in the central and in the peripheral cornea. Rather in each patient the

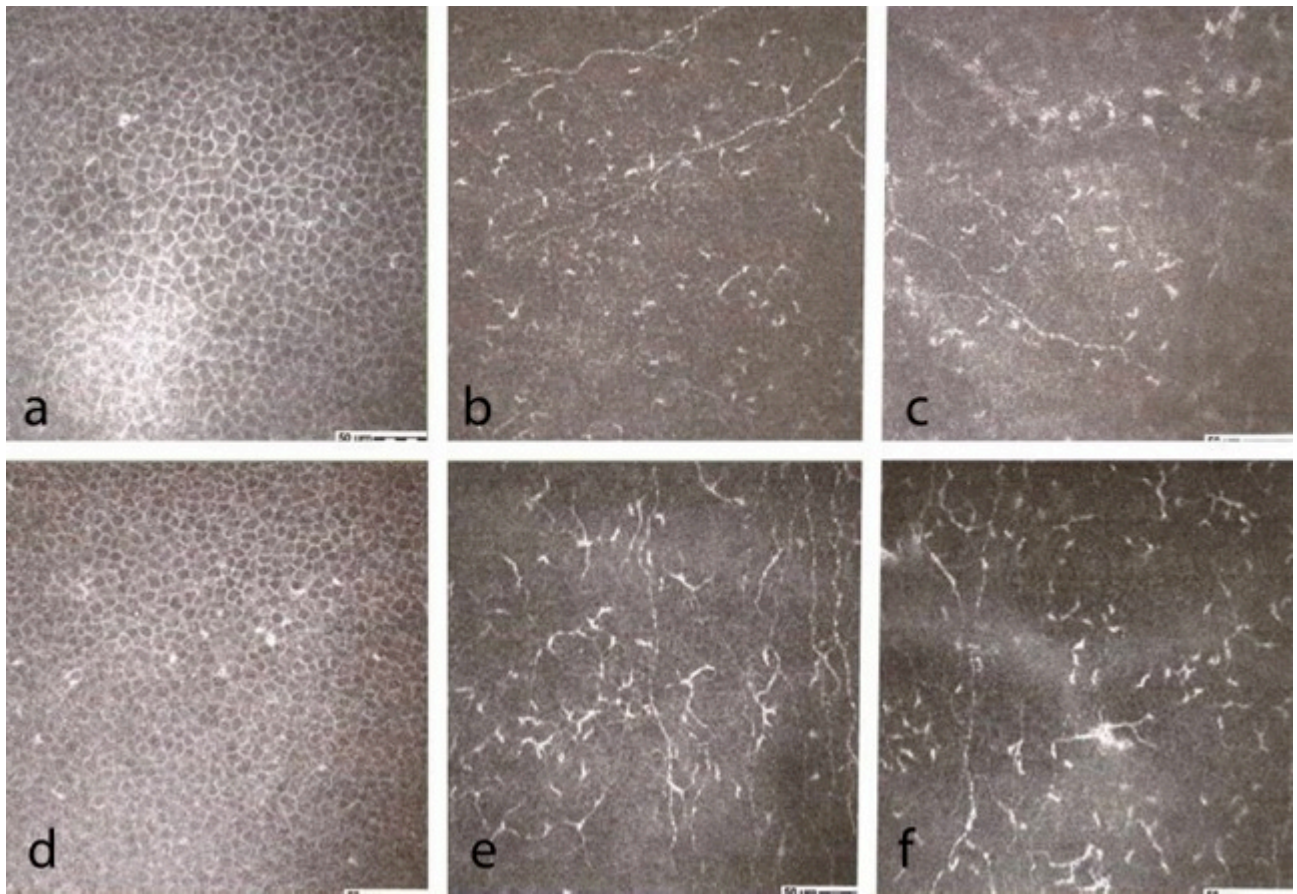

Fig. (4). Confocal microscopic evaluation in SSDE: **a.** intermediate epithelial cells, central corneal sectors; **b.** sub-basal nerve plexus, central corneal sectors; **c.** sub-epithelial nerve plexus, central corneal sectors; **d.** intermediate epithelial cells, peripheral corneal sectors; **e.** sub-basal nerve plexus, peripheral corneal sectors; **f.** sub-epithelial nerve plexus, peripheral corneal sectors.

morphology of the cells was typical: in some patients the cells had a dendritic morphology irrespective of the area investigated.

A correlation between LCs density and evaluation of signs and symptoms of dry eye can't be established. Recently it has been reported that alterations in nerve cell morphology rather than density, together with an increase in APCs, can be responsible for the corneal mechanical hypersensitivity in SSDE patients [31].

In conclusion this study, finding APCs corneal cells (LCs) using confocal microscopy, demonstrated the activation of an inflammatory and immunological reaction in cornea of dry eye patients (both NSSDE and SSDE patients).

Actually we don't have a precise diagnostic test to assess the amount of inflammation in the ocular surface of dry eye patients to suggest a customized clinical approach. The increased density of APCs in the sub-basal and sub-epithelial layers is not present only in SSDE patients. Recently it has been reported in Meibomian gland disease also [32, 33], although in this group of patients as well as in NSSDE the density is significantly lower than in SSDE patients.

We believe that confocal microscopy can be an important diagnostic tool in the evaluation of dry eye disease, with possible therapeutical implications. The finding of an important inflammatory and immunological activation can suggest a different and more "aggressive" therapeutical

protocol, with anti-inflammatories or corticosteroids or ciclosporine. Confocal microscopy might also prove useful in the follow-up of dry eye patients.

CONFLICT OF INTEREST

The authors confirm that this article content has no conflict of interest.

ACKNOWLEDGEMENTS

Declared none.

REFERENCES

- [1] McGinnigle S, Naroo SA, Eperjesi F. Evaluation of dry eye. *Surv Ophthalmol* 2012; 57(4): 293-316.
- [2] McCarty CA, Bansal AK, Livingston PM, Stanislavsky YL, Taylor HR. The epidemiology of dry eye in Melbourne, Australia. *Ophthalmology* 1998; 105: 1114-9.
- [3] Bjerrum KB. Keratoconjunctivitis sicca and primary Sjogren's syndrome in a Danish population aged 30-60 years. *Acta Ophthalmol Scand* 1997; 75: 281-6.
- [4] Schein OD, Munoz B, Tielsch JM, Bandeen-Roche K, West S. Prevalence of dry eye among the elderly. *Am J Ophthalmol* 1997; 124: 723-8.
- [5] Moss SE, Klein R, Klein BE. Prevalence of and risk factors for dry eye syndrome. *Arch Ophthalmol* 2000; 118 (9): 1264-8.
- [6] Research in dry eye: report of the Research Subcommittee of the International Dry Eye WorkShop. *Ocular Surface* 2007; 5 (2): 179-93.
- [7] Poole TR, Graham EM. Ocular manifestations of rheumatologic disorders. *Curr Opin Ophthalmol* 1999; 10(6): 458-63.

- [8] Shiboski SC, Shiboski CH, Criswell L, *et al.* Sjögren's International Collaborative Clinical Alliance (SICCA) Research Groups. American College of Rheumatology classification criteria for Sjögren's syndrome: a data-driven, expert consensus approach in the Sjögren's International Collaborative Clinical Alliance cohort. *Arthritis Care Res (Hoboken)* 2012; 64(4): 475-87.
- [9] Nichols KK, Mitchell GL, Zadnik K. The repeatability of clinical measurements of dry eye. *Cornea* 2004; 23 (3): 272-85.
- [10] Engelmann TW. Über die Hornhaut des Auges, Leipzig. In: Virchow H, ed. *Graefe-Saemisch Handbuch der Gesamten Augenheilkunde*. 2nd ed. Leipzig: Engelmann 1867; pp. 30.1.
- [11] Rosenberg ME, Tervo TM, Muller LJ, *et al.* *In vivo* confocal microscopic after herpes keratitis. *Cornea* 2002; 21 (3): 265-9.
- [12] Zhivov A, Stave J, Vollmar B, Guthoff R. *In vivo* confocal microscopic evaluation of Langerhans cell density and distribution in the corneal epithelium of healthy volunteers and contact lens wearers. *Cornea* 2007; 26 (1): 47-54.
- [13] Zhivov A, Stave J, Vollmar B, Guthoff R. *In vivo* confocal microscopic evaluation of Langerhans cell density and distribution in the normal human corneal epithelium. *Graefes Arch Clin Exp Ophthalmol* 2005; 243 (10): 1056-61.
- [14] Villani E, Baudouin C, Efron N, *et al.* *In vivo* confocal microscopy of the ocular surface: from bench to bedside. *Curr Eye Res* 2014; 39(3): 213-31.
- [15] Villani E, Mantelli F, Nucci P. *In-vivo* confocal microscopy of the ocular surface: ocular allergy and dry eye. *Curr Opin Allergy Clin Immunol* 2013; 13(5): 569-76.
- [16] Jalbert I, Stapleton F, Papas E, *et al.* *In vivo* confocal microscopy of the human cornea. *Br J Ophthalmol* 2003; 87(2): 225-36.
- [17] Weed KH, MacEwen CJ, Cox A, McGhee CN. Quantitative analysis of corneal microstructure in keratoconus utilising *in vivo* confocal microscopy. *Eye (Lond)* 2007; 21(5): 614-23.
- [18] Jacobi C, Jacobi A, Kruse FE, Cursiefen C. Tear film osmolarity measurements in dry eye disease using electrical impedance technology. *Cornea* 2011; 30(12): 1289-92.
- [19] Mastropasqua L, Nubile M, Lanzini M, *et al.* Epithelial dendritic cell distribution in normal and inflamed human cornea: *in vivo* confocal microscopy study. *Am J Ophthalmol* 2006; 142(5): 736-44.
- [20] Lin H, Lin V, Dong N, *et al.* Changes in corneal epithelial layer inflammatory cells in aqueous tear-deficient dry eye. *Invest Ophthalmol Vis Sci* 2010; 51(1): 122-8.
- [21] Marsovszky L, Resch MD, Németh J, *et al.* *In vivo* confocal microscopic evaluation of corneal Langerhans cell density, and distribution and evaluation of dry eye in rheumatoid arthritis. *Innate Immun* 2012; 19(4): 348-54.
- [22] Villani E, Galimberti D, Del Papa N, Nucci P, Ratiglia R. Inflammation in dry eye associated with rheumatoid arthritis: cytokine and *in vivo* confocal microscopy study. *Innate Immun* 2013; 19(4): 420-7.
- [23] Dekaris I, Zhu SN, Dana MR. TNF- α regulates corneal Langerhans cell migration. *J Immunol* 1999; 162 (7): 4235-39.
- [24] Hamrah P, Zhang Q, Liu Y, Dana MR. Novel characterization of MHC class II-negative population of resident corneal Langerhans cell-type dendritic cells. *Invest Ophthalmol Vis Sci* 2002; 43 (3): 639-46.
- [25] Thoft RA, Friend J. The X, Y, Z hypothesis of corneal epithelial maintenance. *Invest Ophthalmol Vis Sci* 1983; 24 (10): 1442-3.
- [26] Banchereau J, Steinman RM. Dendritic cells and the control of the immunity. *Nature* 1998; 392 (6673): 245-52.
- [27] Yamagami S, Hamrah P, Miyamoto K, *et al.* CCR5 chemokine receptor mediates recruitment of MHC class II-positive Langerhans cells in the mouse corneal epithelium. *Invest Ophthalmol Vis Sci* 2005; 46 (4): 1201-7.
- [28] Niederkorn JY. Effect of cytokine migration of Langerhans cells on corneal allograft survival. *Eye* 1995; 9 (2): 215-8.
- [29] Pflugfelder SC, Jones D, Ji Z, Afonso A, Monroy D. Altered cytokine balance in the tear fluid and conjunctiva of patients with Sjögren's syndrome keratoconjunctivitis sicca. *Curr Eye Res* 1999; 19(3): 201-11.
- [30] Labbé A, Brignole-Baudouin F, Baudouin C. Ocular surface investigations in dry eye. *J Fr Ophthalmol* 2007; 30(1): 76-97.
- [31] Tuisku IS, Konttinen YT, Konttinen LM, Tervo TM. Alterations in corneal sensitivity and nerve morphology in patients with primary Sjögren's syndrome. *Exp Eye Res* 2008; 86(6): 879-85.
- [32] Sullivan BD, Whitmer D, Nichols KK, *et al.* An objective approach to dry eye disease severity. *Invest Ophthalmol Vis Sci* 2010; 51(12): 6125-30.
- [33] Villani E, Magnani F, Viola F, *et al.* *In vivo* confocal evaluation of the ocular surface morpho-functional unit in dry eye. *Optom Vis Sci* 2013; 90(6): 576-86.

Received: August 18, 2014

Revised: September 2, 2014

Accepted: September 2, 2014

© Machetta *et al.*; licensee Bentham Open.

This is an open access article licensed under the terms of the Creative Commons Attribution Non-Commercial License (<http://creativecommons.org/licenses/by-nc/3.0/>) which permits unrestricted, non-commercial use, distribution and reproduction in any medium, provided the work is properly cited.